REVIEWS

Hand osteoarthritis: clinical phenotypes, molecular mechanisms and disease management

Michelle Marshall¹, Fiona E. Watt², Tonia L. Vincent² and Krysia Dziedzic¹*

Abstract | Osteoarthritis (OA) is a highly prevalent condition, and the hand is the most commonly affected site. Patients with hand OA frequently report symptoms of pain, functional limitations and frustration in undertaking everyday activities. The condition presents clinically with changes to the bone, ligaments, cartilage and synovial tissue, which can be observed using radiography, ultrasonography or MRI. Hand OA is a heterogeneous disorder and is considered to be multifactorial in aetiology. This Review provides an overview of the epidemiology, presentation and burden of hand OA, including an update on hand OA imaging (including the development of novel techniques), disease mechanisms and management. In particular, areas for which new evidence has substantially changed the way we understand, consider and treat hand OA are highlighted. For example, genetic studies, clinical trials and careful prospective imaging studies from the past 5 years are beginning to provide insights into the pathogenesis of hand OA that might uncover new therapeutic targets in the disease.

Osteoarthritis (OA) is one of the leading causes of disability worldwide¹. With the average age of the general population increasing, the impact of OA and joint pain is set to rise². Disabling hand pain is a common complaint, affecting ~12% of individuals aged over 50 years in the UK general population³. For many of these individuals, this symptom can be ascribed to hand OA, which is the most common form of OA. Hand OA is a heterogeneous condition, often involving multiple joints⁴, and can have distinct (but sometimes overlapping) patterns of joint involvement: for example, OA of the interphalangeal joints (IPJs) and/or the first carpometacarpal joint (CMCJ)⁵.

A gap exists between guidelines for the management of hand OA and current standards of treatment. Health-care inititatives such as JIGSAW-E (Joint Implementation of Guidelines for Osteoarthritis in Western Europe; funded by EIT-Health) aim to close the evidence–practice gap for OA⁷ by implementing international guidelines and quality standards. A common misconception is that OA of the hands affects the quality of life of individuals less than OA of the lower limbs, and many patients are encouraged to believe that hand OA is an inevitable result of ageing and that nothing can be done to improve the disease symptoms. These unfounded assumptions make prioritizing health care for hand OA a challenge.

In this Review, we provide an overview of the epidemiology, presentation and burden of hand OA and present areas where in the past 5 years new evidence has substantially changed the way we understand, consider and treat hand OA. We include updates on the imaging of hand OA and the development of novel imaging techniques, and advances in knowledge of disease mechanisms and the management of hand OA.

EpidemiologyDefinitions of hand OA

Hand OA can be defined in a number of ways: by the ACR clinical criteria¹¹; by structural changes determined by imaging (most frequently using plain radiography; so-called radiographic hand OA); and by radiographic changes accompanied by the presence of typical symptoms (pain, aching or stiffness; referred to as symptomatic hand OA). For the latter two categories, a range of different definitions, particularly radiographic definitions¹², has been used in the study of hand OA (BOX 1).

Radiographically, hand OA is characterized, as with other forms of OA, by joint space narrowing (JSN), osteophyte formation (which, for any joint, is pathognomonic of radiographic OA), subchondral sclerosis and subchondral cyst formation. Researchers have attempted to improve the detection of early disease features (including features that might not be evident by plain radiograph) by using MRI or ultrasonography; however, these techniques have not found a place in the diagnosis of hand OA in the clinic to date¹³.

- Research Institute for Primary Care and Health Sciences, Arthritis Research UK Primary Care Centre, David Weatherall Building, Keele University, Keele, UK.
- ²Arthritis Research UK Centre for Osteoarthritis Pathogenesis, Kennedy Institute of Rheumatology, University of Oxford, Nuffield Department of Orthopaedics, Rheumatology and Musculoskeletal Sciences (NDORMS), Oxford, UK.
- *e-mail: k.s.dziedzic@ keele.ac.uk

https://doi.org/10.1038/ s41584-018-0095-4

Key points

- Hand osteoarthritis (OA) is highly prevalent, and individuals with this condition frequently report symptoms of pain, functional limitations and frustration in undertaking everyday activities.
- Clinical imaging is not recommended for the diagnosis or routine monitoring of patients with hand OA unless an alternative diagnosis is suspected.
- MRI and ultrasonography findings have provided insight into hand OA pathology, but further prospective studies are required to inform on how features of the disease change over time.
- Hand OA is multifactorial in aetiology with evidence for the involvement of abnormal mechanical loading and hereditary factors, whereas the contribution of inflammation to pathogenesis remains contentious.
- Recommendations for core treatments in the management of hand OA should be integrated into clinical practice to improve the quality of care for patients.
- A greater understanding of the presentation, pathogenesis and disease course is needed to help provide targeted therapy with existing and new treatments.

Prevalence

Hand OA is a highly prevalent condition with a wellrecognized female preponderance that is particularly notable in patients with severe symptomatic disease presenting to secondary care 14,15. Estimates of the prevalence of hand OA vary depending on the definition of hand OA used, as well as by the age, sex and geographical area of the population studied, and can also be influenced by genetic factors, occupation and diet. Of the various hand OA definitions, radiographic hand OA is associated with the highest prevalence, ranging from 21% in a US population to 92% in a Japanese population¹⁶⁻¹⁸. By contrast, the prevalence of symptomatic hand OA is much lower than radiographic hand OA, ranging from 3% in Iranian and Chinese populations to 16% in a US population¹⁹⁻²¹. Prevalence estimates for hand OA are generally higher than those reported for hip and knee OA (hip OA: radiographic 1.0-45.0% and symptomatic 0.9-7.4%; knee OA: radiographic 7.1 – 70.8% and symptomatic 5.4 – 24.2%)¹⁶. The prevalence of hand OA is also higher in some groups of individuals, such as in patients with an HIV-1 infection, than in the general population²².

Incidence and progression

The distinction between incidence (occurrence of the disease) and progression (development towards a more advanced stage of the disease) of hand OA is somewhat arbitrary and depends on the case definition of the disease used. With this caveat in mind, in one study of a US population, the lifetime risk of developing symptomatic hand OA in at least one hand by the age of 85 years was estimated at 40%, with 47% of women and 25% of men developing the disease in this population²³. The annual incidence of hand OA varies between 0.2% and 4.7% for radiographic hand OA and between 0.1% and 1.1% for symptomatic hand OA irrespective of age, sex and geographical location^{24–26} (TABLE 1). The incidence of hand OA peaks at the age of 50 in women and greatly exceeds the incidence measured for men at that age²⁷. Progression of hand OA is usually slow, and only few hand joints exhibit changes in each patient²⁵. The rates of radiographic progression vary from 3.2% to

23.5% per year depending on the population studied, the grading scale used and whether the definition of progression also incorporates incident OA (that is, new-onset OA) 24,28 (TABLE 2).

Disease presentation and burdenSigns and symptoms

OA is considered a condition of the whole joint, rather than just the articular cartilage, and signs and symptoms can arise from the cartilage, underlying bone, synovium, muscles, tendons and ligaments (or the sites of ligament insertion into the bone)^{29,30}. Symptoms commonly include pain, stiffness and limitation or restriction of movement such as a decrease of grip and/or pinch strength. Signs of hand OA include 'nodes' of the affected IPJs (firm swellings over the superolateral and dorsal aspects of the distal interphalangeal joints (DIPJs) and proximal interphalangeal joints (PIPJs), known as Heberden and Bouchard nodes, respectively) and deformities such as squaring of the thumb base (FIG. 1). Inflammation can produce redness, warmth, effusion and/or soft tissue swelling.

Individuals with hand OA can be divided into different subgroups depending on the joints in the hands that are affected; these subgroups consist of nodal OA, first CMCJ OA and another presentation called erosive hand OA, in which the subchondral bone is affected by central erosions. First CMCJ OA is thought to occur most frequently, followed by nodal IPJ OA, a non-nodal form of IPJ OA and erosive hand OA⁵. However, apart from first CMCJ OA, which frequently occurs in isolation, there is considerable overlap in presentations among these subgroups, suggesting shared aetiologies⁵.

First CMCI OA. Patients with first CMCI OA have increased pain sensitivity, a reduced range of motion in thumb abduction and a decreased combined thumb abduction and index finger extension strength compared with healthy individuals³¹. Notable associations between self-reported pain and function have been reported for these patients. Furthermore, compared with healthy individuals, patients with this condition have reduced grip and pinch strength³², including a decrease in cylindrical grasp and key pinch strength that can begin in the early stages of disease^{33,34}. Some of these presentations might be due to changes in the structure and composition of the joint and changes in the innervation of the dorsal radial ligament, which has an important proprioceptive and stabilizing role for the thumb base³⁵. In individuals with symptomatic first CMCJ OA, the presence of both ligament ruptures and dorsal subluxation is a common finding on MRI^{36,37}. The grind test (where the examiner exerts pressure while rotating the joint to test whether pain or crepitus are elicited) has frequently been used to determine the presence of first CMCJ OA38. However, in a 2014 study, the traction-shift (subluxation-relocation) test (where the examiner provokes subluxation and relocation of the joint passively to test whether pain is elicited) had higher sensitivity, specificity and positive and negative predictive values for first CMCJ OA than the grind test³⁹.

Box 1 | Commonly used definitions of hand OA by category

Clinical

- ACR hand osteoarthritis (OA) criteria¹¹: hand pain, aching or stiffness and three
 of the following four criteria:
- Hard tissue enlargement of two or more of ten selected joints^a
- Hard tissue enlargement of two or more distal interphalangeal joints (DIPJs)
- Fewer than three swollen metacarpophalangeal joints (MCPJs)
- Deformity of at least one of ten selected joints^a

(As used in REFS^{55,75,211–213})

Radiographic

- Kellgren–Lawrence^{214,215} grade 2 or greater in at least one hand joint (as used in REFS^{21,22,26,75,216–221})
- Kellgren–Lawrence grade 2 or greater in at least two hand joints (as used in REFS^{135,222})
- Kellgren-Lawrence grade 2 or greater in two of three groups of hand joints (DIPJs, proximal interphalangeal joints (PIPJs), the first carpometacarpal joint (CMCJ) and/or the scaphotrapezial joint (STJ)) (as used in REFS²²³⁻²²⁵)
- Altman atlas score⁴⁴ of 1 or more for osteophytes or joint space narrowing in one or more hand joints (as used in REFS²²⁶⁻²²⁸)

Symptomatic

- Hand pain, aching or stiffness and the presence of at least one hand joint with a Kellgren–Lawrence grade 2 or greater (as used in REFS^{20,21,229})
- Hand pain, aching or stiffness and the presence of Kellgren–Lawrence grade 2 or greater in the same joint, with at least one hand joint affected (as used in REF.²⁶)
- Hand joint symptoms and the presence of at least one hand joint with radiographic OA in the same hand (as used in REF.²³)

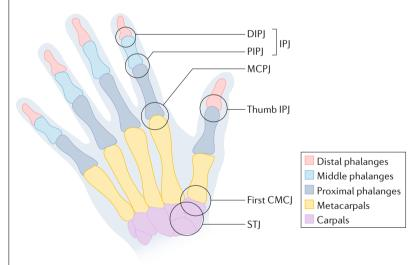

^aThe ten selected joints refers to the second and third DIPJ, the second and third PIPJ and the CMCJ of both hands

Nodal OA. Nodes are the hallmark of nodal OA and most frequently affect the DIPJs (Heberden nodes), followed by the thumb IPJs and the PIPJs (Bouchard nodes). The pattern of joints affected by nodes is similar to the pattern of joints affected by radiographic features⁴⁰, but although the presence of nodes is associated with underlying radiographic OA, IPJ OA can present with tenderness and bony enlargement without nodal involvement⁴¹. Nodal OA occurs more often in women than in men and occurs most often in the dominant hand, suggesting the involvement of mechanical and hormonal factors⁴⁰. Patients with nodal OA frequently have synovitis, osteophytes, cartilage loss and central and marginal erosions⁴²; aesthetic

discomfort is also common⁴³. A strong positive association between the presence of nodes and radiographic OA (in particular, the occurrence of JSN) supports the notion that a clinical observation of nodes can be taken as an indication of hand OA without the need for radiographic assessment⁴⁰.

Erosive hand OA. The predominant features of erosive hand OA are central erosions and collapse of the subchondral bone. The term erosive OA is arguably a misnomer, as central erosions are evident in many patients to some degree depending on the imaging modality used^{44,45}; hence, this condition probably represents an extreme phenotype of these changes. Although erosive hand OA is commonly considered a separate disease, increasing evidence suggest that this condition is a severe form of hand OA 42,46,47. Erosive hand OA can affect the first CMCI as well as the IPIs, but patients rarely have erosive OA of both the first CMCJ and the IPJs (most patients have central erosions exclusively in one or the other)48. Erosive OA of the IPJ occurs predominantly in women, whereas erosive OA of the first CMCI occurs more often in men than in women⁴⁸. Erosive hand OA has a higher clinical burden than non-erosive forms of hand OA, and the associated disability might be as severe as that associated with rheumatoid arthritis (RA), depending on the setting^{49,50}.

Inflammatory changes, including synovitis and tenosynovitis (determined clinically as soft tissue swelling and by ultrasonography) and effusions and central and marginal erosions (determined by MRI), are frequently observed in patients with either erosive hand OA or nodal OA42. The frequency and patterns of joints affected by erosive disease and severe non-erosive forms of hand OA are similar^{46,47}. However, progression of synovitis, joint effusion and radiographic OA occurs more frequently in patients with erosive hand OA than in patients with non-erosive forms of hand OA (independently of the amount of synovitis and radiographic structural damage present at baseline)51,52. Furthermore, the findings of a 2016 study indicated that patients with erosive hand OA had a higher level of inflammation (including a higher power Doppler activity, which is an indicator of the level of vascularization) than patients with non-erosive hand OA, suggesting that the inflammatory phenotype differs in erosive and non-erosive forms of hand OA52. This concept requires further investigation.

Individual and societal burden

The presence of hand OA frequently affects the ability of an individual to undertake everyday activities^{53,54}. Symptomatic hand OA is associated with poor self-reported general health, although the strength of this association varies by country and is often partially mediated by impaired physical hand function⁵⁵. In a number of studies, the presence of hand OA and pain related to hand OA has been associated with atherosclerosis and cardiovascular disease^{56–60}. This association is analogous to the increased cardiovascular mortality observed in patients with painful OA of the large joints compared with the general population⁶¹; this increased

Table 1 | Reported incidence rates for hand osteoarthritis

Study	Population	n	Incidence	Follow-up time period	Annual incidence		
Radiographic hand osteoarthritis							
Haugen et al. (2017) ²⁵	OAI (study cohort), USA	407	18.9%	4 years	4.7%		
Haugen et al. (2011) ²¹	Framingham, USA	810	Women: 34.6%Men: 33.7%	Median 8.7 (IQR 7.9–9.5) years	Women: 4.0%Men: 3.9%		
Paradowski et al. (2010) ²⁴⁴	Lund, Sweden	97	14.4%	Mean 9.6 (SD 0.4) years	1.5%		
Chaisson et al. (1997) ²²¹	Framingham, USA	458	Overall: 83%Women: 87%Men: 76%	24 years	Overall: 3.5%Women: 3.6%Men: 3.2%		
Bagge et al. (1992) ²⁴⁵	Goteborg, Sweden	74	DIPJ: 13.6%PIPJ: 13.6%First CMCJ: 4.9%	4 years	DIPJ: 3.4%PIPJ: 3.4%First CMCJ: 1.2%		
Kallman et al. (1990) ²⁴	BLSA (study cohort), USA	84	 Individuals aged <40 years: 56/1,000 person-years Individuals aged 40–59 years: 69/1,000 person-years Individuals aged ≥60 years: 106/1,000 person-years 	 Age < 60: mean 23.5 (SEM±0.25) years Age ≥ 60: mean 16.9 (SEM±0.45) 	 Individuals aged ≤40 years: 0.2% Individuals aged 40–59 years: 0.3% Individuals aged ≥60 years: 0.6% 		
Plato et al. (1979) ²⁴⁶	BLSA (study cohort), USA	65	47.7%	Mean 13.45 (range 12.00–16.00) years	3.5%		
Symptomatic hand osteoar	thritis						
Haugen et al. (2011) ²¹	Framingham, USA	810	Women: 9.7%Men: 4.0%	Median 8.7 (IQR 7.9–9.5) years	Women: 1.1%Men: 0.5%		
Oliveria et al. (1995) ²⁶	Massachusetts, USA	~130,000	100/100,000 person-years	1 year	0.1%		
Clinical diagnosis of hand osteoarthritis ^a							
Yu et al. (2015) ²⁴⁷	CIPCA (database), UK	94,955	1.3%	1 year	1.3%		
Prieto-Alhambra et al. (2014) ²⁷	SIDIAP (database), Spain	3,266,826	2.4/1,000 person-years	Median 4.45 (IQR 4.19–4.98) years	0.1%		

BLSA, Baltimore Longitudinal Study of Aging; CIPCA, Consultations in Primary Care Archive; CMCJ, carpometacarpal joint; DIPJ, distal interphalangeal joint; IQR, interquartile range; OAI, Osteoarthritis Initiative; PIPJ, proximal interphalangeal joint; SD, standard deviation; SEM, standard error of the mean; SIDIAP, Sistema d'Informació per al Desenvolupament de la Investigació en Atenció Primària. *Consultation rate for clinical diagnosis.

mortality is assumed to be caused by decreased load-bearing exercises, but the association with hand OA suggests the involvement of other factors. Conversely, some data from the past 3 years would indicate that individuals with hand OA have a similar risk of all-cause and cardiovascular disease-specific mortality to the general population^{61,62}.

Patients with hand OA are frequently dissatisfied with the appearance of their hands, especially patients with Heberden and Bouchard nodes, joint deformity and/or erosive hand OA⁴³. Aesthetic dissatisfaction has negative effects on the patient symptoms, including increasing the level of pain and stiffness and decreasing the function of the hand; aesthetic dissatisfaction is also associated with depression, anxiety and negative perceptions by the patients about their illness^{43,63,64}. Patients with hand OA can have a distorted mental representation of pain in the hand, and normalization of this distortion by multisensory illusions might offer pain relief⁴⁵.

Although much is known about the economic burden of hand OA in terms of the direct costs of some treatments, less is known about the indirect costs of this condition such as loss of productivity⁶⁶⁻⁶⁸. For example, in one study, arthroplasty surgery for first CMCJ OA often

resulted in substantial time off work⁶⁹. Further research is required in this area.

Imaging *Radiography*

For decades, radiography has been used to determine the presence and severity of hand OA and to examine disease progression in both clinical and research settings, including in randomized controlled trials (RCTs)^{70,71}. This technology is widely available, inexpensive and is an acceptable procedure to patients. However, the inability to view non-bony structures (such as the joint capsule, synovium, ligaments and tendons and their entheseal attachment to the bone) using radiography and the insensitivity of this technique in detecting structural pathology limit its utility in both settings compared with other imaging modalities. For these reasons, and as hand OA can often be reliably diagnosed on the basis of clinical presentations, EULAR and the National Institute for Health and Care Excellence (NICE) do not recommend imaging for the routine diagnosis of hand OA8,72, although imaging might be useful in excluding other conditions^{72,73}. Routine imaging is not recommended for clinical monitoring unless there is an unexpected and

Table 2 | Reported progression rates for hand osteoarthritis

Study	Population	n	Progression	Follow-up time period	Annual progression rate			
Radiographic definition (with incorporation of incidence rate)								
Haugen et al. (2017) ²⁵	OAI (study cohort), USA	994	59.4%	4 years	14.9%			
Haugen et al. (2017) ⁷⁶	Oslo, Norway	69	62.3%	Mean 4.7 (SD 0.4) years	13.3%			
Bijsterbosch et al. (2014) ²⁴⁸ and Bijsterbosch et al. (2011) ²⁴⁹	GARP (study cohort), Netherlands	236	Overall: 52.5%Osteophyte progression: 44.9%JSN progression: 25.8%	Mean 6.1 (range 5.0–7.8) years	Overall: 8.6%Osteophyte progression: 7.4%JSN progression: 4.2%			
Bijsterbosch et al. (2013) ¹³¹	GARP (study cohort), Netherlands	161	Overall: 60%Osteophyte progression: 53%JSN progression: 32%	6 years	Overall: 10.0%Osteophyte progression: 8.8%JSN progression: 5.3%			
Bijsterbosch et al. (2013) ¹³¹	GARP (study cohort), Netherlands	128	Overall: 39%Osteophyte progression: 24%JSN progression: 29%	2 years	Overall: 19.5%Osteophyte progression: 12.0%JSN progression: 14.5%			
Paradowski et al. (2013) ²⁵⁰ and Paradowski et al. (2010) ²⁴⁴	Lund, Sweden	118	59.3%	Mean 9.6 (SD 0.4) years	6.2%			
Yusuf et al. (2011) ²⁵¹	GARP (study cohort), Netherlands	164	33.5%	Mean 6.0 (SD 0.6)	5.6%			
Botha-Scheepers et al. (2009) ²⁵²	GARP (study cohort), Netherlands	172	Osteophyte progression: 21.5%JSN progression: 19.2%	2 years	Osteophyte progression: 10.8%JSN progression: 9.6%			
Botha-Scheepers et al. (2007) ²⁸	GARP (study cohort), Netherlands	184	 Osteophyte progression: 47% (probands) and 42% (siblings) JSN progression: 34% (probands) and 37% (siblings) 	2 years	 Osteophyte progression: 23.5% (probands) and 21.0% (siblings) JSN progression: 17.0% (probands) and 18.5% (siblings) 			
Cvijetić et al. (2004) ²⁵³	Croatia	186	 DIPJs: 59.9% (women) and 54.5% (men) PIPJs: 34.9% (women) and 33.7% (men) First CMCJ: 41.2% (women) and 49.9% (men) 	10 years	 DIPJs: 6.0% (women) and 5.5% (men) PIPJs: 3.5% (women) and 3.4% (men) First CMCJ: 4.1% (women) and 5.0% (men) 			
Kallman et al. (1990) ²⁴	BLSA (study cohort), USA	177	 • Individuals aged <40 years: 50% • Individuals aged 40–59 years: 50% • Individuals aged ≥60 years: 50% 	• Individuals aged <40 years: 15.8 years • Individuals aged 40–59 years: 12.4 years • Individuals aged ≥60 years: 8.9 years	 • Individuals aged <40 years: 3.2% • Individuals aged 40–59 years: 4.0% • Individuals aged ≥60 years: 5.6% 			
Radiographic definition (v	vithout incorpord	ation of incidenc	e rate)					
Haugen et al. (2011) ²¹	Framingham, USA	464	• Women: 96.4% • Men: 91.4%	Median 8.7 (IQR 7.9–9.5) years	• Women: 11.1% • Men: 10.5%			
Güler-Yüksel et al. (2011) ²²²	GARP (study cohort), Netherlands	181	31.7%	2 years	15.9%			
Hassett et al. (2006) ²⁵⁴	Chingford, UK	Osteophytes: 222JSN: 308	Osteophyte progression: 72.5%JSN progression: 64.0%	11 years	Osteophyte progression: 6.6%JSN progression: 5.8%			
Plato et al. (1979) ²⁴⁶	BLSA (study cohort), USA	29	72.4%	Mean 13.45 (range 12.00–16.00) years	5.4%			
MRI-based definition (witl	h incorporation o	f incidence rate)						
Haugen et al. (2017) ⁷⁶	Oslo, Norway	69	58.0%	Mean 4.7 (SD 0.4) years	12.3%			

 $BLSA, Baltimore\ Longitudinal\ Study\ of\ Aging;\ CMCJ,\ carpometacarpal\ joint;\ DIPJ,\ distal\ interphalangeal\ joint;\ GARP,\ Genetics,\ Arthrosis\ and\ Progression;\ IQR,\ interquartile\ range;\ JSN,\ joint\ space\ narrowing;\ OAI,\ Osteoarthritis\ Initiative;\ PIPJ,\ proximal\ interphalangeal\ joint;\ SD,\ standard\ deviation.$

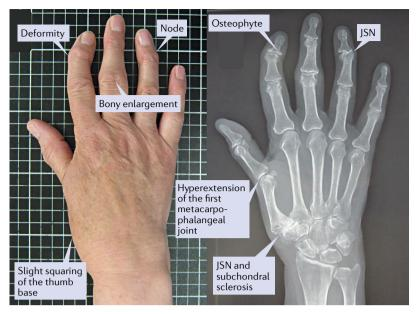

Fig. 1 | Features of hand osteoarthritis. A photographic image of an individual's hand showing squaring of the thumb base and bony enlargement, nodes and deformity of the interphalangeal joints and the corresponding radiograph displaying osteophytes, joint space narrowing (JSN) and subchondral sclerosis at the thumb base and interphalangeal joints are provided.

rapid change in symptoms or clinical characteristics that suggest an alternative diagnosis such as RA or psoriatic arthritis (PsA⁷².)

Radiography still has a place in the research setting; however, which scoring methods to use are still debated and might depend on the objective of the study and the population studied (for example, patients with erosive versus patients with non-erosive forms of hand OA)^{74,75}. Although radiography might have a low sensitivity in detecting features in early disease, the ability of this technique to detect hand OA progression over 5 years is similar to that of 1.0 Tesla MRI, although these imaging modalities do not always detect progression in the same joints⁷⁶. Given that the cost of radiography is lower than that of MRI, radiography is the suggested imaging modality of choice in observational studies with a long follow-up period⁷⁶.

Advances in ultrasonography and MRI

In the past 10 years, the use of ultrasonography and MRI for assessing patients with hand OA has increased, providing greater insight into the pathology of the disease and increased evidence that these imaging modalities have a higher sensitivity than radiography in determining the presence of pathological features such as osteophytes, JSN and central erosions^{47,77-81}. Using ultrasonography and MRI, researchers have shown that inflammatory changes in the synovium and at the enthesis of the hands are a common finding in hand OA^{30,82,83}. Bone marrow lesions (BMLs) are also detectable in the hands by MRI (consistent with other joints affected by OA)^{30,84}.

Ultrasonography enables real-time multiplanar imaging at a relatively low cost. With this approach, inflammatory and structural changes can be observed without

the use of ionizing radiation or the need for a contrast agent; however, this technique is operator-dependent, and bony structures such as cysts and BMLs cannot be detected. Several ultrasonography scoring systems for hand OA have been developed for grading pathological features as well as for use in research studies^{80,85,86}. On the basis of inter-observer and inter-reliability scores, the Outcome Measures in Rheumatology (OMERACT) group has endorsed the scoring of osteophytes using the Mathiessen atlas^{13,80}. However, although ultrasonography is reliable for determining healthy cartilage or a total loss of cartilage, the use of the ultrasonographic atlas for grading the severity of cartilage pathology is not supported¹³. Ultrasonography findings have good concordance with MRI findings^{42,87}, but the associations between ultrasonography findings and symptoms have differed across various studies 36,82,83,88,89.

Although MRI is more expensive and takes a longer time to scan patients than other imaging modalities, this imaging modality is important in OA research (including in clinical trials), as it enables the visualization of all joint structures through different pulse sequences in multiple planes⁹⁰. The Oslo hand OA MRI scoring system includes assessments of osteophytes, JSN, central erosions, cysts, BMLs, malalignment, collateral ligament pathology, synovitis and flexor tenosynovitis in the DIPJs and PIPJs91. This scoring system has good intra-rater and inter-rater reliability, has good construct validity (in relation to joint tenderness) and has higher sensitivity in determining the presence of osteophytes and erosions than radiography, CT or ultrasonography; however, this approach is time consuming because of the number of features and sites that require examination81,91-93. In patients with erosive hand OA, the presence of synovitis and BMLs has been assessed by the Oslo hand OA MRI scoring system, and has shown good intra-rater and inter-rater reliability and is associated with clinical symptoms, demonstrating good construct validity94.

The Oslo hand OA MRI scoring system has been refined, and the updated version, referred to as the HOAMRIS scoring system, includes measurements of the volume and extent of damage to the joint surface (to enable an improved assessment of central erosions compared with the Oslo hand MRI scoring system), excludes the assessment of collateral ligament pathology and flexor tenosynovitis and combines the assessments of the proximal and the distal joint surfaces (which were graded separately for the Oslo scoring system) for grading central erosions, cysts and BMLs95. The HOAMRIS scoring system has good inter-reader reliability for cross-sectional readings but has lower longitudinal reliability, which is thought to be because of the small range of change scores for many of the features. The responsiveness of this scoring system to change (as assessed by the standardized response means) at the patient level (that is, the sum scores for all DIPJs and PIPJs) is good for all assessed features, except for cysts and BMLs96.

A number of imaging features are associated with disease progression. For example, incident synovitis and BMLs determined on MRI are associated with incident joint tenderness after 5 years⁹⁷. Baseline MRI-defined

synovitis, BMLs and JSN predict radiographic progression in hand OA over 2 and 5 years ^{98,99}. Baseline and persistent ultrasonography features including synovitis, joint effusion and power Doppler ultrasonographic activity in hand joints are associated with radiographic progression in the same joints after 2 and 5 years ^{100,101}.

Researchers have used ultrasonography to measure the treatment response of individuals with hand OA after intramuscular and intra-articular injections of steroid or other agents^{36,102,103}. However, understanding how inflammatory features in individual hand joints change over time is important to determine whether ultrasonography is a valid measure of assessing response to treatment. In a longitudinal study of patients with hand OA, inflammatory features that included synovial thickening, effusion or a power Doppler ultrasonography signal were consistently present in most patients over a 3-month period; however, in individual joints, the inflammatory features changed over time, with persistent inflammatory features found in only 19% of the hand joints¹⁰⁴. Further investigation in other study populations and over different time periods is recommended before ultrasonography is used as the primary outcome measure in assessing treatment response in individuals' hand joints.

Developments in CT

CT enables more detailed visualization of the bone structures than radiography, MRI or ultrasonography (although this approach requires a high dose of ionizing radiation); hence, in the past few years, this technology has been used for research purposes in hand OA. By using high-resolution peripheral quantitative CT (HR-pQCT), a technique that is based on CT but is able to achieve higher resolution images over a smaller field of view, researchers could show that new bone formation is more common at the cartilage-bone interface and joint margins in hand OA than in PsA¹⁰⁵. Additionally, disease-associated bone formation is located predominately on the palmar and dorsal sites in hand OA, whereas PsA has more widespread involvement, suggesting that different mechanisms of aberrant bone formation occur in these two conditions¹⁰⁵. Findings from 3D CT imaging show that the curvature of the trapezial and first metacarpal articular surface of patients with early CMCJ OA differs from that of younger or older healthy individuals¹⁰⁶. Additionally, using MicroCT (radiographic imaging in 3D on a small scale), researchers have identified differences in the structure and configuration of the trapezium trabecular bone in individuals with and without first CMCJ OA107. These findings indicate that morphological changes of the bones and joints can occur at the thumb base in hand OA.

Novel imaging methods in development

Following the advancement of laser technology, several optical imaging modalities have been developed that might be applicable to hand OA¹⁰⁸ (BOX 2), including diffuse optical tomography, fluorescence optical imaging and optical coherence tomography as well as related techniques such as photoacoustic imaging. These techniques offer low-risk (non-ionizing radiation) imaging,

differentiation between the soft tissues in the hand and fast processing times ¹⁰⁸. To date, these techniques have been predominantly used for in vitro and ex vivo applications, whereas their use in vivo, particularly in patients with hand OA, is limited and is still undergoing development and testing ¹⁰⁹. The use of systemic contrast agents for some of these applications might limit their use and acceptability to patients.

Symptoms and structural pathology

Discordance or weak associations between clinical symptoms and radiographic structural changes are frequently reported in OA, and hand OA is no exception¹¹⁰. However, it is possible that imaging modalities that are more sensitive than those currently in use could reveal stronger associations. In a 2015 systematic review of various cross-sectional studies, the researchers concluded that MRI-defined BMLs, osteophytes, bone attrition and cysts were not associated with hand pain severity¹¹¹. However, various MRI-defined features (such as moderate or severe synovitis, BMLs, central erosions, cartilage attrition and osteophytes), in addition to various ultrasonography-determined features (such as osteophytes, synovitis and the absence of joint cartilage), have been associated with tenderness in the same joints^{79,92,110}. Furthermore, the cumulative effects of OA in multiple hand joints is associated with more severe hand pain¹¹², functional limitation⁹² and weaker grip and pinch strength 18,92,113. Little is known about the course of symptoms in hand OA over time and how they relate to structural pathology. Inflammation (as determined by ultrasonography) has been associated with the progression of radiographic hand OA and the subsequent development of bone erosions114,115; however, further longitudinal research will enable a better understating of the disease processes and could help identify potential targets for treatment.

Disease mechanisms

Studying the pathogenesis of hand OA is difficult: researchers have limited access to diseased tissue, and for tissue that is available, the quantities obtained for molecular analysis are small. Healthy donor tissue (to use as a control) is rarely available, and no animal models of hand OA exist. In addition to the epidemiological and in depth prospective imaging studies detailed above, our understanding of hand OA disease pathways comes from a combination of genetic data analysis and the outcomes (positive or negative) of clinical studies.

An important question to address is whether hand OA shares similar pathogenic pathways with OA at other joint sites. Of the common aetiological factors, perhaps the most important factor is abnormal mechanical loading. Although the joints of the hands are not weight bearing, they are nonetheless load bearing. Evidence for the involvement of mechanical loading in the development of hand OA is best demonstrated by the higher prevalence of OA in the dominant hand than in the non-dominant hand (80% of right-handed individuals with hand OA are predominately affected in their right hand)¹¹⁶ and the lack of disease in the immobilized hand (for example, owing to hemiparesis or polio) of some

Box 2 | Novel and alternative imaging methods in development applicable to hand OA

Diffuse optical tomography and photoacoustic imaging

In diffuse optical tomography (DOT), light from the near-infrared spectral region is passed through tissues, and the spatial and temporal variation in light absorption and scattering is measured and used to construct tomographic images²³⁰. Using 3D DOT, researchers could distinguish between distal interphalangeal joints affected by osteoarthritis (OA) and healthy joints²³¹. After further methodological refinements, this technique could distinguish between patients with hand OA and patients with psoriatic arthritis or healthy individuals²³². Incorporating photoacoustic imaging with DOT improves the image resolution, enabling better differentiation of bone from soft tissue²³³.

Fluorescence optical imaging

In fluorescence optical imaging (FOI), tissues are illuminated with a light source that can range from ultraviolet to infrared; this light excites fluorophores that have been introduced through a fluorescence contrast media that accumulates at sites of inflammation ^{234,235}. In one study investigating the use of FOI in OA, which looked at joints of the hand, the researchers noted that although similar proportions of individuals with inflammation were distinguished using FOI and grey-scale or power Doppler ultrasonography in patients with either OA or rheumatoid arthritis, a particular phase of fluorescent dye flooding in (phase 2) FOI might be more informative in OA²³⁶.

Optical coherence tomography

Optical coherence tomography (OCT) employs light from the infrared end of the spectrum, which is passed through the tissues under investigation; the resulting reflections are measured, and cross-sectional images are produced. OCT can be used to visualize cartilage in the first carpometacarpal joint and to detect early changes including thickening of the cartilage and changes to the articular surface that are consistent with histology findings²³⁷. Additionally, overlaying the OCT images onto CT images can help with the visualization of cartilage²³⁷.

Trabecular bone texture

The texture of trabecular bone is quantifiable, and changes in bone texture are observable in early OA at the knee 238,239 . Work using directional fractal signals has now extended this finding to the smaller regions of the hands, and the use of augmented variance orientation transform (AVOT) has the potential to be useful in the early detection and prediction of hand OA 240 .

Positron emission mammography

Positron emission mammography (PEM) is a nuclear medicine modality that has been used to detect or characterize breast cancer. The PEM scanner has a small field of view but is comparable to a standard PET or CT scan for evaluating hand OA²⁴¹.

Photography

A system for scoring hand OA from photographs offers an alternative method of diagnosing hand OA to clinical or radiographic assessment and is a commonly used, reliable and valid method of scoring hand $OA^{242,243}$. It offers researchers a feasible alternative method of data collection, which might be of particular use for large population-based studies or studies covering wide geographic or remote areas.

patients with OA of the other hand ^{117,118}. Inflammatory changes in the entheses of the interphalangeal joints of patients with hand OA suggest that this tissue is an important area of stress ¹¹⁹. Several features are unique to hand OA. For instance, unlike OA of the large joints, the incidence of hand OA peaks around the time of menopause ²⁷, the early inflammatory phase of disease seems to pre-date bone remodelling, and joint tenderness often seems to improve in individuals over time (T.L.V., unpublished observations).

Genetics of hand OA

Genetic studies can provide powerful insights into pathogenesis. Hand OA has the highest estimated heritability of all types of OA (approximately 60%)¹²⁰. A comprehensive review published in 2008 summarized all genetic studies in hand, hip, knee and spine OA, drawing from the literature published up until 2006^{121} . This study revealed just two candidate gene associations that had been replicated for hand OA: genetic variants in ACAN (encoding aggrecan, an integral component of the extracellular matrix in cartilaginous tissue) and HFE (encoding homeostatic iron regulator, a protein associated with haemochromatosis)¹²¹. Since this study, five genome-wide association studies (GWASs)^{122–126}

and numerous candidate gene studies have been published. For convenience, gene candidates can be grouped into three areas according to their putative role in disease (FIG. 2): those that are associated with growth factor signalling 123,124,127-130, those that contribute to the integrity and calcification of the extracellular matrix of cartilage 122,125,131-135 and those that relate to inflammatory pathways^{126,136-140}. Two GWASs in hand OA deserve further attention. The first was a study in Iceland in which two loci were identified: one on chromosome 1, a rare variant associated with severe hand OA (no further allelic characterization was given), and a second common set of variants on chromosome 15, all in ALDH1A2 (REF. 126). ALDH1A2 encodes the enzyme retinal dehydrogenase 2 (ALDH1A2), which catalyses the synthesis of cellular retinoic acid. The polymorphic variants in ALDH1A2 are hypomorphic (that is, associated with lower levels of ALDH1A2 in hand OA cartilage)¹⁴¹. Retinoic acid is essential for forelimb development in the embryo and is a potentially interesting target, as this metabolite has anti-inflammatory effects on many different cell types including chondrocytes142. Paradoxically, chondrocyte biologists use retinoic acid to stimulate cartilage catabolism (albeit at supra-physiological levels)143.

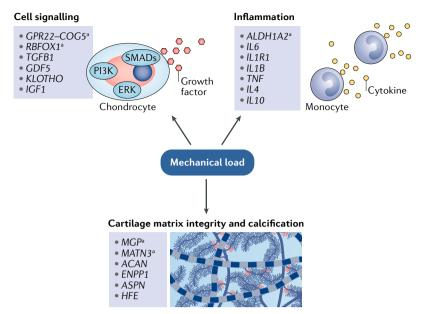

Fig. 2 | Predicted molecular drivers of hand osteoarthritis by genetic association. Mechanical load is central to the pathogenesis of hand osteoarthritis (OA) and influences growth factor bioavailability, inflammation and matrix degradation. The genes shown in this figure have been linked to radiographic or symptomatic hand OA in at least one study (some of which have not been replicated). ERK; extracellular-signal-regulated kinase; PI3K, phosphoinositide 3-kinase. "Genetic associations that were identified by genome-wide scans (the other associations were identified using candidate gene approaches).

The second study, a 2017 GWAS from the Netherlands, identified a locus on chromosome 12, close to MGP^{125} . This gene, also identified in a previous candidate gene study¹³³, encodes matrix Gla protein (MGP), which is responsible for preventing calcification of cartilage; the hypomorphic function associated with the risk variant might predispose individuals to abnormal chondrocalcinosis and altered biomechanical properties of the cartilage. MGP is known to be regulated by transforming growth factor- β (TGF β), and so it is of interest that candidate gene studies from the past few years have added further support for the association of hand OA with polymorphic variants in genes encoding TGF β family members 131,132,136. These associations are consistent with the purported chondroprotective role of TGF β in the joint.

Sex hormones and hand OA

All types of OA have a higher prevalence in postmenopausal women than in premenopausal women, but the relationship that hand OA has with the typical time of menopause onset seems to be unique and robust^{27,144}. For instance, perimenopausal symptoms (such as hot flushes and irregular menstrual cycles) commonly occur at the time of presentation with hand OA¹⁴⁴. Whether this relationship is due to the loss of the established anti-inflammatory and pro-reparative effects of oestrogen or related to fluctuations in other sex hormones is currently unclear. Both oestrogen and testosterone regulate the expression of ALDH1A family members¹⁴⁵, and it is tempting to speculate that there might be important crosstalk between retinoic acid and oestrogen signalling in the perimenopausal period.

Inflammation and hand OA

The role of inflammation in hand OA remains particularly contentious. Although it is widely accepted that inflammatory changes (including clinical and imaging-based synovitis) occur in disease, these changes are typically relatively modest in hand OA compared with inflammatory arthritides such as RA¹⁴⁶, and the pathogenic role of inflammation is far from certain. Data from prospective imaging studies show that baseline synovitis on MRI or ultrasonography predicts radiographic progression or central erosion, respectively^{99,114,115,147} However, it is worth bearing in mind that the presence of BMLs and JSN also predicts progressive disease⁹⁹, and so it is possible that inflammation is a consequence rather than a cause of progressive disease.

A wide range of OA serum or plasma biomarkers have been investigated in hand OA, which can provide insight into disease development. These biomarkers include various inflammatory markers, such as C-reactive protein and adipokines, and markers of cartilage or bone homeostasis, such as type II collagen^{148,149}. In one small sub-study of 18 patients from a 2016 hand OA clinical trial, serum IL-1 levels were associated with loss of hand function and radiological erosions¹⁵⁰. Although this study raises the possibility that erosive and non-erosive OA have different biomarker profiles, to date, biomarker characterization remains less developed for hand OA than it is for OA at other sites such as the knee. Currently, there are no validated serum or plasma biomarkers for diagnosing hand OA, stratifying its severity or predicting its progression or response to treatment.

Results from clinical trials can also aid in the understanding of disease pathogenesis. Intra-articular steroid therapy is routinely used in many cases to treat symptomatic hand OA. A 2015 RCT of 60 patients with symptomatic hand OA showed that steroid (triamcinolone) injection in combination with lidocaine (a local anaesthetic) resulted in a statistically significant improvement in the patients' hands in terms of pain on movement and physician's assessment of swelling compared with treatment with lidocaine alone¹⁵¹. Interestingly, lidocaine injection alone resulted in a striking response in the patients in this study, and five secondary disease activity measures did not differ between the two groups. The emphasis on targeting inflammation in hand OA has been further unsettled by the negative results of several RCTs in hand OA using traditional anti-inflammatory or 'anti-synovial' agents. These findings include a failure to demonstrate a difference between placebo treatment and treatment with hydroxychloroquine152,153, anti-TNF agents^{154,155} or IL-1-targeting strategies¹⁵⁶.

Advances in therapy

The management of hand OA combines both non-pharmacological and pharmacological approaches. Surgical treatments are offered to those with severe symptoms and for whom conservative approaches have failed²⁹. In this section, we describe findings from original studies produced within the past 5 years for core recommendations (a range of self-management support), first-line analgesia and novel pharmacological targets.

Non-pharmacological therapies

In a 2017 systemic review, Lue and colleagues¹⁵⁷ provided an update on an earlier review¹⁵⁸ of non-surgical therapies for hand OA, and the reader is directed to this manuscript for an appraisal of the quality of some of the studies discussed below. In this section, a summary of the core and adjunctive treatments and surgery are briefly provided.

Core interventions: self-management support. Self-management programmes for hand OA can include a range of approaches such as providing the patient with written information on hand OA and self-management approaches, giving advice on hand exercises and joint education (such as joint protection strategies and pacing of activities), weight management strategies and using new models of care^{159,160}. For example, Moe et al. ¹⁶⁰ concluded that the use of an integrated, multidisciplinary care model, although not superior in clinical outcomes, resulted in greater patient-reported satisfaction than usual care.

Written information on the underlying disease and self-management approaches, such as the OA guidebook¹⁶¹, are essential components of the core management of hand OA, although limited evidence is available for the effectiveness of hand OA education alone. In the trial that tested an OA consultation model (which consisted of an OA guidebook, an OA consultation with a general practitioner and a subsequent follow-up with a practice nurse in a dedicated OA clinic), the supply of written information by general practitioners and practice nurses to patients increased from 4% to 28% in the model OA consultation arm, whereas no changes from baseline were observed in the control arm (which consisted of usual care alongside a resource pack of written advice for patients)162. Although implementation of this model did not improve the health status of patients, it did improve the implementation of clinical guidelines (the NICE OA recommendations) by clinicians and allied health professionals, along with the use of self-management approaches159.

Education on maintaining joint health is often described as 'joint protection education' or 'joint education'. In the SMOOTH (Self-Management of Osteoarthritis of the Hand) study, which included community-dwelling adults (aged 50 years and over) with ACR-defined hand OA, the individuals who attended occupational therapy classes for joint protection education (using written patient information from an Arthritis Research UK booklet¹⁶³) were twice as likely to respond to treatment than those who did not attend the classes¹⁶⁴.

Several trials of hand exercise for hand OA^{165–167} have been published in the past few years, along with a Cochrane systematic review¹⁶⁸. Exercise is recognized as an effective analgesic therapy for those with OA at any site¹⁶⁹. However, despite continued efforts to identify the specific benefits of exercises for hand OA, the Cochrane review¹⁶⁸ found that the magnitude of the benefit of exercise and which exercises should be prescribed are still uncertain. For complex interventions, blinding the therapist or patient to the intervention is difficult, and in large studies, self-report questionnaires

are often used, which contribute to a low quality rating of the study when assessed in systematic reviews. The findings suggest that recommending one approach to exercise over another is not possible at present for hand OA. Few studies have investigated the cost-effectiveness of exercise in the management of hand OA, but findings from the SMOOTH study show that hand exercises, delivered in classes by occupational therapists, could be a cost-effective approach over 12 months⁶⁶.

The association of obesity and hand OA is continually debated^{170,171}. Weight management forms part of a holistic approach to managing OA in general, and as hand OA often coexists with OA in other sites, consultations for hand OA provide an opportunity to offer weight management advice and referral to services if a patient is overweight, as recommended by NICE quality standards^{8,9}.

Adjunctive conservative therapies. Several systematic reviews have been published in the past few years on the use of non-surgical treatments for first CMCJ OA^{172,173}. Local treatments such as splints (pre-fabricated or custom orthotics worn on the affected joint) might offer warmth, support and stabilization of joints that are normally painful on movement. However, there continues to be uncertainty about the exact mechanism of action of splints and regarding their optimal design and instructions for use to maximize adherence and safety. Soft splints, off the shelf splints and splints worn at night-time might be more acceptable to patients than hard splints, custom made splints or splints to be worn during the day^{174–176}.

Researchers have investigated splints or orthoses for first CMCJ OA¹⁷⁷⁻¹⁸¹ and IPJ OA^{157,172,173,182} as well as pressure gloves for hand arthritis¹⁸³. However, currently, what type of splint is best is unclear, and data are inconsistent as to whether splints provide symptom relief in the hand¹⁵⁷. The use of splints does improve function and pinch strength in patients with first CMCJ OA^{172,173}. Most studies of splinting have a high risk of bias because of difficulties in establishing or maintaining participant blinding or including true sham devices, but the inclusion of a placebo splint in new upcoming studies such as the OTTER (OA of the Thumb Therapy) trial gives an opportunity to address some of the key limitations of previous trials of splinting¹⁷⁴⁻¹⁷⁶.

Other non-pharmacological therapies. Several other therapies that have been tested for the treatment of hand OA include spa therapy¹⁸⁴, joint mobilization¹⁸⁵, taping¹⁸⁶ and ultrasound therapy¹⁸⁷. Although evidence is limited for the efficacy of such treatments, these approaches have been recommended in various clinical guidelines for the management of hand OA such as the EULAR Hand OA recommendations^{29,188,189}.

Pharmacological therapies

First-line analgesia: topical treatments. Topical NSAIDs are recommended in international and national guidelines as a first-line pharmacological treatment option for symptomatic hand OA (owing to their superior safety profile to oral analgesics^{8,188} and improved efficacy

compared with oral paracatamol ¹⁹⁰ and placebo ¹⁹¹). Overall, topical NSAIDs are superior to placebo for relieving pain and improving function in OA ¹⁹¹. Although salicylate gel is associated with higher withdrawal rates owing to adverse events, the remaining topical NSAIDs are not associated with any increased local or systemic adverse events ¹⁹¹. The benefits of topical NSAIDs have been summarized elsewhere ¹⁹², but there is still uncertainty over the relative efficacy of topical NSAIDs compared with the efficacy of other topical treatments such as capsaicin.

Topical capsaicin, an extract of hot chilli pepper, is recommended for the treatment of OA pain8, but studies of this treatment in hand OA are limited. In a 2014 systematic review¹⁹³ of RCTs of topical capsaicin use in OA, which included five double-blind RCTs and one case-crossover trial, only one study included patients with hand OA. Capsaicin was reported to be safe and well tolerated across all the included studies, with no evidence of systemic toxicity¹⁹³. This treatment is associated with mild burning at the application site, which peaks after 1 week and declines over time¹⁹³. Capsaicin might therefore be more suited to patients who lack inflammatory signs and have persistent pain or neuropathic symptoms, which aligns with the use of capsaicin for neuropathic pain associated with other conditions. Capsaicin treatment efficacy warrants further investigation.

Local analgesia. Injecting drugs such as glucocorticoids directly into the joints provides local symptomatic relief and offers another option in addition to core treatment. Interest in the use of intra-articular injection therapy in hand OA continues^{151,194–198}, as this approach is preferable to surgical approaches in elderly patients with comorbidities¹⁹⁸.

The benefits and harms of intra-articular therapies were assessed in a 2016 systematic literature review and meta-analysis; this analysis included trials that investigated the efficacy or safety of any intra-articular therapy in first CMCJ and IPJ OA compared with placebo or other treatments for which pain was the main outcome¹⁹⁸. A total of 13 trials (including 864 patients with hand OA, 11 trials of patients with OA of the first CMCJ and 2 trials of patients with OA of the IPJs) were included. The results of a meta-analysis of two trials comparing intra-articular corticosteroids and placebo treatment in patients with first CMCJ OA indicated that intra-articular corticosteroids resulted in no improvement in pain. Synthetic hyaluronan also seemed inefficacious compared with placebo in patients with first CMCJ OA. However, in one trial of patients with OA of the IPJs, the patients receiving corticosteroids had considerable improvements in pain during movement compared with the patients receiving placebo¹⁵¹. The authors of the systematic review¹⁹⁸ concluded that intra-articular injection of corticosteroids or hyaluronan do not seem more effective than placebo in first CMCJ OA. However, the placebo response can be large, and intra-articular use in combination with other modalities such as splinting might still be a relevant option.

Adjunctive analgesia. Paracetamol is prescribed for hand OA if topical treatments are ineffective or not tolerated⁸, although the effect size of this therapy in the treatment of large joint OA might be smaller than previously thought¹⁹⁰. If ineffective, and following careful assessment of the risks and benefits to the individual, oral NSAIDs (such as naproxen), cyclooxygenase 2 (COX2; also known as PTGS2) inhibitors or opiates might be introduced. These drugs should generally be used sparingly and only when required to limit the risk of toxicity. A proton pump inhibitor should be prescribed along with NSAIDs to protect against NSAID-induced gastrointestinal adverse events¹⁹⁹. In a 2015 study of patients with first CMCJ OA²⁰⁰, in the small number of participants included in the final analysis (n = 19), the patients receiving naproxen had a considerable reduction in brain activity in areas commonly associated with pain perception compared with those patients receiving placebo.

The use of several novel agents has been investigated for the treatment of hand OA and typically involves the re-purposing of disease-modifying anti-rheumatic drugs or biologic therapies licensed for use in RA: these therapies include adalimumab, a monoclonal antibody to TNF154, hydroxychloroquine153, doxycycline201 and GCSB-5, a herb extract²⁰². Evidence from these studies suggests that adalimumab and hydroxychloroquine are not effective in treating hand OA pain^{153,154}. Further studies are needed to identify oral treatments that improve hand pain or modify the course of disease. Several drug trials in OA, including ongoing trials, might be relevant to hand OA and have been reviewed elsewhere²⁰³. The ongoing clinical trials include drugs that inhibit inflammatory mechanisms (such as GM-CSF²⁰⁴ and anti-IL-6 (REF.²⁰⁵)), but novel targets relevant to other OA mechanisms might be needed to move the field forward.

Nutraceuticals are not recommended by NICE for the management of OA, but researchers have investigated their effects in hand OA. In a systematic review of oral chondroitin for OA, including hand OA, chondroitin treatment (alone or in combination with glucosamine) was associated with a short-term benefit in terms of pain relief compared with placebo (although most of the studies assessed were of low quality)²⁰⁶. The low risks associated with chondroitin might account for its popularity as an over-the-counter supplement in individuals with hand OA, but more evidence is needed to advocate the use of this supplement in routine clinical practice.

Surgery. Surgery in hand OA is recommended for patients who are refractory to non-surgical management⁸. In a survey of 163 patients with first CMCJ OA, the results confirmed that patients predominantly visit hand surgeons seeking treatment to reduce pain and that improvements in function and aesthetic image are a lower priority for these patients²⁰⁷. The findings highlight the need to elicit patients' expectations before treatment and to discuss potential treatment outcomes in order to achieve optimal gain from surgery. Placebo-controlled RCTs for many surgical procedures carried out for the treatment of hand OA are lacking.

Guidelines and implementation

Guidelines have previously been published that address the clinical management of hand OA^{8,29,208,209}, including the newly released 2018 update from EULAR¹⁸⁸. However, ensuring the uptake of guidelines in clinical practice is challenging^{159,162}. Improvements are needed in the ways of recording hand OA diagnosis in primary care and evaluating the quality of hand OA care, including the implementation of guidelines. Demonstrating an association between the implementation of clinical guidelines and improvements in the health status and function of patients is difficult in real world settings¹⁵⁹. This field of investigation is growing; for example, ways in which to measure the quality of care that include valid quality indicators and demonstrate the effects of implementation are now high on the research agenda.

Regarding research guidelines, a preliminary core set of outcomes has been developed by OMERACT using Delphi exercises and systematic literature review²¹⁰. In clinical trials of symptom modification, the minimum outcomes should include assessments of pain, physical function, joint activity and hand strength as well as global patient assessment. For clinical trials examining structure modification as well as observational studies, structural damage should also be examined²¹⁰. Finally, guidelines on imaging in hand OA clinical trials are also available⁷¹.

Conclusion

Hand OA is a common, disabling, heterogeneous condition. Studies in the past few years have provided some advances in our understanding of the burden and underlying mechanisms of hand OA as well as

regarding hand OA therapy, but there is much still to understand. Localized therapies for hand OA such as hand exercises and topical treatments offer small but clinically important amounts of symptomatic relief in hand OA and should arguably be more widely used. Hydroxychloroquine, previously used anecdotally off label to treat severe forms of the disease, is now known to be ineffective in the treatment of established symptomatic radiographic hand OA and should not be used in such patients. The lack of efficacy of many anti-rheumatic drugs in hand OA has catalysed a re-evaluation of potential disease targets. The disappointing results from clinical trials reaffirm the need for a better understanding of basic underlying disease mechanisms, and arguably a better method for identifying and stratifying patients with early disease and/or who are at high risk of progression, at a time when disease processes might be susceptible to intervention.

In primary care management, the diagnosis of hand OA without the use of imaging is still recommended by international guidelines⁸. A better approach for classifying and coding the disease is needed. Such an approach is essential for improving the delivery of quality care for this common condition. Guidelines such as the newly updated 2018 EULAR recommendations¹⁸⁸ for the management of hand OA will continue to improve the quality of care for patients with hand OA, provided that steps are taken to accelerate the implementation of such guidance into every day practice.

Published online: 10 October 2018

- Global Burden of Disease Study 2013 Collaborators. Global, regional, and national incidence, prevalence, and years lived with disability for 301 acute and chronic diseases and injuries in 188 countries, 1990–2013: a systematic analysis for the Global Burden of Disease study 2013. Lancet 386, 743–800 (2015).
- Cross, M. et al. The global burden of hip and knee osteoarthritis: estimates from the global burden of disease 2010 study. *Ann. Rheum. Dis.* 73, 1323–1330 (2015).
- Dziedzic, K. et al. The impact of musculoskeletal hand problems in older adults: findings from the North Staffordshire Osteoarthritis Project (NorStOP). Rheumatology (Oxford). 46, 963–967 (2007).
- Kloppenburg, M. & Kwok, W. Y. Hand osteoarthritis a heterogeneous disorder. *Nat. Rev. Rheumatol.* 8, 22–31 (2011).
- Marshall, M. et al. Subsets of symptomatic hand osteoarthritis in community-dwelling older adults in the United Kingdom: prevalence, inter-relationships, risk factor profiles and clinical characteristics at baseline and 3-years. Osteoarthr. Cartil. 21, 1674–1684 (2013).
- Kloppenburg, M. Hand osteoarthritisnonpharmacological and pharmacological treatments. Nat. Rev. Rheumatol. 10, 242–251 (2014).
- EIT Health. Joint implementation of guidelines for oSteoArthritis in Western Europe (JIGSAW-E). EIT Health https://www.eithealth.eu/jigsaw-e (2018).
- National Institute for Health & Care Excellence.
 Osteoarthritis: care and management in adults.
 NICE https://www.nice.org.uk/guidance/cg177 (2014).
- National Institute for Health & Care Excellence.
 Osteoarthritis. NICE https://www.nice.org.uk/guidance/qs87 (2015).
- Dziedzic, K. S. et al. Self management, joint protection and exercises in hand osteoarthritis: a randomised controlled trial with cost effectiveness analyses. BMC Musculoskelet. Disord. 12, 156 (2011).
- 11. Altman, R. et al. The American College of Rheumatology criteria for the classification and

- reporting of osteoarthritis of the hand. *Arthritis Rheum.* **33**, 1601–1610 (1990). Marshall, M., Dziedzic, K. S., van der Windt, d.A.
- Hammer, H. B. et al. Global ultrasound assessment of structural lesions in osteoarthritis: a reliability study by the OMERACT ultrasonography group on scoring cartilage and osteophytes in finger joints. Ann. Rheum. Dis. 75. 402–407 (2016).
- Srikanth, V. K. et al. A meta-analysis of sex differences prevalence, incidence and severity of osteoarthritis. Osteoarthr. Cartil. 13, 769–781 (2005).
- 15. Punzin, L., Ramonda, R. & Sfriso, P. Erosive osteoarthritis. *Best. Pract. Res. Clin. Rheumatol.* **18**, 739–758 (2004)
- Pereira, D. et al. The effect of osteoarthritis definition on prevalence and incidence estimates: a systematic review. Osteoarthr. Cartil. 19, 1270–1285 (2011).
- Sowers, M., Lachance, L., Hochberg, M. & Jamadar, D. Radiographically defined osteoarthritis of the hand and knee in young and middle-aged African American and Caucasian women. Osteoarthr. Cartil. 8, 69–77 (2000)
- Kodama, R. et al. Prevalence of hand osteoarthritis and its relationship to hand pain and grip strength in Japan: the third survey of the ROAD study. Mod. Rheumatol. 26, 767–773 (2016).
- Davatchi, F. et al. Epidemiology of rheumatic diseases in Iran from analysis of four COPCORD studies. Int. J. Rheum. Dis. 19, 1056–1062 (2016)
- Zhang, Y. et al. Lower prevalence of hand osteoarthritis among Chinese subjects in Beijing compared with white subjects in the United States: the Beijing Osteoarthritis study. Arthritis Rheum. 48, 1034–1040 (2003).
- Haugen, I. K. et al. Prevalence, incidence and progression of hand osteoarthritis in the general population: the Framingham Osteoarthritis study. *Ann. Rheum. Dis.* 70, 1581–1586 (2011).

- Tomi, A.-L. et al. Increased prevalence and severity of radiographic hand osteoarthritis in patients with HIV-1 infection associated with metabolic syndrome: data from the cross-sectional METAFIB-OA study. 75, 2101–2107 (2016).
- Qin, J. et al. Lifetime risk of symptomatic hand osteoarthritis: the Johnston County Osteoarthritis Project. Arthritis Rheumatol. 69, 1204–1212 (2017).
- Kallman, D. A., Wigley, F. M., Scott Jr, W. W., Hochberg, M. C. & Tobin, J. D. The longitudinal course of hand osteoarthritis in a male population. *Arthritis Rheum.* 33, 1323–1332 (1990).
- Haugen, I. K., Magnusson, K., Turkiewicz, A. & Englund, M. The prevalence, incidence, and progression of hand osteoarthritis in relation to body mass index, smoking, and alcohol consumption. J. Rheumatol. 44, 1402–1409 (2017).
- Oliveria, S. A., Felson, D. T., Reed, J. I., Cirillo, P. A. & Walker, A. M. Incidence of symptomatic hand, hip, and knee osteoarthritis among patients in a health maintenance organization. *Arthritis Rheum.* 38, 1134–1141 (1995).
- Prieto-Alhambra, D. et al. Incidence and risk factors for clinically diagnosed knee, hip and hand osteoarthritis: influences of age, gender and osteoarthritis affecting other joints. *Ann. Rheum. Dis.* 73, 1659–1664 (2014).
- Botha-Scheepers, S. A. et al. Influence of familial factors on radiologic disease progression over two years in siblings with osteoarthritis at multiple sites: a prospective longitudinal cohort study. Arthritis Rheum. 57, 626–632 (2007).
- Zhang, W. et al. EULAR evidence based recommendations for the management of hand osteoarthritis: report of a task force of the EULAR Standing Committee for International Clinical Studies Including Therapeutics (ESCISIT). Ann. Rheum. Dis. 66, 377–388 (2007).
- Tan, A. L. et al. High-resolution magnetic resonance imaging for the assessment of hand osteoarthritis. *Arthritis Rheum.* 52, 2355–2365 (2005).

- Villafañe, J. H. & Valdes, K. Combined thumb abduction and index finger extension strength: a comparison of older adults with and without thumb carpometacarpal osteoarthritis. J. Manipulative. Physiol. Ther. 36, 238–244 (2013).
- Cantero-Tellez, R., Martin-Valero, R. & Cuesta-Vargas, A. Effect of muscle strength and pain on hand function in patients with trapeziometacarpal osteoarthritis. A cross-sectional study. *Reumatol Clin.* 11, 340–344 (2015).
- McQuillan, T. J., Kenney, D., Crisco, J. J., Weiss, A. P. & Ladd, A. L. Weaker functional pinch strength is associated with early thumb carpometacarpal osteoarthritis. Clin. Orthop. Relat. Res. 474, 557–561 (2016).
- Coughlan, M. J. et al. Reduction in cylindrical grasp strength is associated with early thumb carpometacarpal osteoarthriis. Clin. Orthop. Relat. Res. 475, 522–528 (2017).
- Mobargha, N., Ludwig, C., Ladd, A. L. & Hagert, E. Ultrastructure and innervation of thumb carpometacarpal ligaments in surgical patients with osteoarthritis. *Clin. Orthop. Relat. Res.* 472, 1146–1154 (2014).
- Mallinson, P. I., Tun, J. K., Farnell, R. D., Campbell, D. A. & Robinson, P. Osteoarthritis of the thumb carpometacarpal joint: correlation of ultrasound appearances to disability and treatment response. *Clin. Radiol.* 68, 461–465 (2013).
- Dumont, C. et al. Osteoarthritis of the carpometacarpal joint of the thumb: a new MR imaging technique for the standardized detection of relevant ligamental lesions. Skeletal Radiol. 43, 1411–1420 (2014).
- Merritt, M. M., Roddey, T. S., Costello, C. & Olson, S. Diagnostic value of clinical grind test for carpometacarpal osteoarthritis of the thumb. *J. Hand Ther.* 23, 261–267 (2010).
 Choa, R. M., Parviz, N. & Giele, H. P. A prospective
- Choa, R. M., Parviz, N. & Giele, H. P. A prospective case-control study to compare the sensitivity and specificity of the grind and traction-shift (subluxation-relocation) clinical tests in osteoarthritis of the thumb carpometacarpal joint. J. Hand Surg. Eur. 39, 282–285 (2014).
- Rees, F. et al. Distribution of finger nodes and their association with underlying radiographic features of osteoarthritis. Arthritis Care. Res. (Hoboken). 64, 533–538 (2012).
- Thaper, A., Zhang, W., Wright, G. & Doherty, M. Relationship between Heberden's nodes and underlying radiographic changes of osteoarthritis. *Ann. Rheum. Dis.* 64, 1214–1216 (2005).
- Vlychou, M., Koutroumpas, A., Alexiou, I., Fezoulidis, I. & Sakkas, L. I. High-resolution ultrasonography and 3.0 T magnetic resonance imaging in erosive and nodal hand osteoarthritis: high frequency of erosions in nodal osteoarthritis. Clin. Rheumatol. 32, 755–762 (2013).
- Hodkinson, B., Maheu, E., Michon, M., Carrat, F. & Berenbaum, F. Assessment and determinants of aesthetic discomfort in hand osteoarthritis. *Ann. Rheum. Dis.* 71, 45–49 (2012).
- Altman, R. D. & Gold, G. E. Atlas of individual radiographic features in osteoarthritis, revised Osteoarthr. Cartil. 15, A1–A56 (2007).
- Verbruggen, G. & Veys, E. M. Numerical scoring systems for the anatomic evolution of osteoarthritis of the finger joints. *Arthritis Rheum.* 39, 308–320 (1996).
- Marshall, M. et al. Erosive osteoarthritis: a more severe form of radiographic hand osteoarthritis rather than a distinct entity? Ann. Rheum. Dis. 74, 136–141 (2015)
- Addimanda, O. et al. Clinical and radiographic distribution of structural damage in erosive and nonerosive hand osteoarthritis. Arthritis Care. Res. (Hoboken). 64, 1046–1053 (2012).
- Kwok, W. Y. et al. The prevalence of erosive osteoarthritis in carpometacarpal joints and its clinical burden in symptomatic community-dwelling adults. Osteoarthr. Cartil. 22, 756–763 (2014).
- Kwok, W. Y. et al. Comparison of clinical burden between patients with erosive hand osteoarthritis and inflammatory arthritis in symptomatic communitydwelling adults: the Keele clinical assessment studies. Rheumatology (Oxford). 52, 2260–2267 (2013).
- Wittoek, R., Cruyssen, B. V. & Verbruggen, G. Predictors of functional impairment and pain in erosive osteoarthritis of the interphalangeal joints: comparison with controlled inflammatory arthritis. *Arthritis Rheum.* 64, 1430–1436 (2012).

- Kortekaas, M. C., Kwok, W. Y., Reijnierse, M., Huizinga, T. W. & Kloppenburg, M. In erosive hand osteoarthritis more inflammatory signs on ultrasound are found than in the rest of hand osteoarthritis. *Ann. Rheum. Dis.* 72, 930–934 (2013).
- Haugen, I. K. et al. Synovitis and radiographic progression in non-erosive and erosive hand osteoarthritis: is erosive hand osteoarthritis a separate inflammatory phenotype? Osteoarthr. Cartil. 24, 647–654 (2016).
- Bukhave, E. B. & Huniche, L. Activity problems in everyday life—patients' perspectives of hand osteoarthritis: "try imagining what it would be like having no hands". *Disabil. Rehabil.* 36, 1636–1643 (2014).
- Bukhave, E. B., la Cour, K. & Huniche, L. The meaning of activity and participation in everyday life when living with hand osteoarthritis. Scand. J. Occup. Ther. 21, 24–30 (2014).
- van Schoor, N. M. et al. Impact of clinical osteoarthritis of the hip, knee and hand on self-rated health in six European countries: the European Project on OSteoArthritis. *Qual. Life. Res.* 25, 1423–1432 (2016).
- Hall, A. J. et al. Association between osteoarthritis and cardiovascular disease: systematic review and meta-analysis. Eur. J. Prev. Cardiol. 23, 938–946 (2016).
- Koutroumpas, A. et al. Erosive hand osteoarthritis is associated with subclinical atherosclerosis and endothelial dysfunction. *Int. J. Biomed. Sci.* 9, 217–223 (2013).
- Jonsson, H. et al. Hand osteoarthritis in older women is associated with carotid and coronary atherosclerosis: the AGES Reykjavik study. Ann. Rheum. Dis. 68, 1696–1700 (2009).
- Courties, A. et al. Coronary heart disease is associated with a worse clinical outcome of hand osteoarthritis: a cross-sectional and longitudinal study. *RMD Open* 3, e000344 (2017).
- Haugen, I. K. et al. Hand osteoarthritis in relation to mortality and incidence of cardiovascular disease: data from the Framingham Heart Study. Ann. Rheum. Dis. 74, 74–81 (2015).
- Kluzek, S. et al. Painful knee but not hand osteoarthritis is an independent predictor of mortality over 23 years follow-up of a population-based cohort of middle-aged women. Ann. Rheum. Dis. 75, 1749–1756 (2016).
- Liu, R. et al. Mortality in osteoarthritis patients. Scand. J. Rheumatol. 44, 70–73 (2015).
- Neuprez, A. et al. Aesthetic discomfort in hand osteoarthritis: results from the Llège Hand Osteoarthritis Cohort (LIHOC). Arthritis Res. Ther. 17, 346 (2015).
- (Oxford). 55, 411–418 (2016).
 65. Gilpin, H. R., Moseley, G. L., Stanton, T. R. & Newport, R. Evidence for distorted menta representation of the hand in osteoarthritis.

 Rheumatology (Oxford). 54, 678–682 (2015).
- Oppong, R. et al. Joint protection and hand exercises for hand osteoarthritis: an economic evaluation comparing methods for the analysis of factorial trials. *Rheumatology (Oxford)*. 54, 876–883 (2015).
- Becker, S. J. et al. Medical services and associated costs vary widely among surgeons treating patients with hand osteoarthritis. Clin. Orthop. Relat. Res. 473, 1111–1117 (2015).
- Marks, M. et al. Healthcare costs and loss of productivity in patients with trapeziometacarpal osteoarthritis. J. Hand. Surg. Eur. 40, 927–934 (2015).
- Wolf, J. M., Atroshi, I., Zhou, C., Karlsson, J. & Englund, M. Sick leave after surgery for thumb carpometacarpal osteoarthritis: a population-based study. *J. Hand Surg. Am.* 43, 439–447 (2018).
 Kloppenburg, M. et al. OARSI clinical trials
- recommendations: design and conduct of clinical trials for hand osteoarthritis. *Osteoarthr. Cartil.* **23**, 772–786 (2015).
- Hunter, D. J. et al. OARSI clinical trials recommendations: hand imaging in clinical trials in osteoarthritis. Osteoarthr. Cartil. 23, 732–746 (2015)
- Sakellariou, G. et al. EULAR recommendations for the use of imaging in the clinical management of peripheral joint osteoarthritis. *Ann. Rheum. Dis.* 76, 1484–1494 (2017).

- Matsos, M. et al. Ultrasound of the hands and feet for rheumatological disorders: influence on clinical diagnostic confidence and patient management. Skeletal Radiol. 38, 1049–1054 (2009).
- Maheu, E. et al. Reproducibility and sensitivity to change of four scoring methods for the radiological assessment of osteoarthritis of the hand. *Ann. Rheum. Dis.* 66, 464–469 (2007).
- Bijsterbosch, J. et al. Reliability, sensitivity to change and feasibility of three radiographic scoring methods for hand osteoarthritis. *Ann. Rheum. Dis.* 70, 1465–1467 (2011).
- Haugen, I. K., Slatkowsky-Christensen, B., Faraj, K., van der Heijde, D. & Kvien, T. K. The comparison of magnetic resonance imaging and radiographs to assess structural progression over 5 years in hand osteoarthritis. Rheumatology (Oxford). 56, 371–377 (2017).
- Keen, H. I. et al. Can ultrasonography improve on radiographic assessment in osteoarthritis of the hands? A comparison between radiographic and ultrasonographic detected pathology. Ann. Rheum. Dis. 67, 1116–1120 (2008).
- 78. Abraham, A. M., Pearce, M. S., Mann, K. D., Francis, R. M. & Birrell, F. Population prevalence of ultrasound features of osteoarthritis in the hand, knee and hip at age 63 years: the Newcastle thousand families birth cohort. BMC Musculoskelet. Disord. 15, 162 (2014).
- Usón, J. et al. Symptomatic and asymptomatic interphalageal osteoarthritis: an ultrasonographic study. Reumatol Clin. 10, 278–282 (2014).
- Mathiessen, A. et al. Ultrasonographic assessment of osteophytes in 127 patients with hand osteoarthritis: exploring reliability and associations with MRI, radiographs and clinical joint findings. *Ann. Rheum. Dis.* 72, 51–56 (2013).
- Haugen, I. K. et al. Comparison of features by MRI and radiographs of the interphalangeal finger joints in patients with hand osteoarthritis. *Ann. Rheum. Dis.* 71, 345–350 (2012).
- Keen, H. I. et al. An ultrasonographic study of osteoarthritis of the hand: synovitis and its relationship to structural pathology and symptoms. *Arthritis Rheum*. 59, 1756–1763 (2008).
- Kortekaas, M. C. et al. Pain in hand osteoarthritis is associated with inflammation: the value of ultrasound. *Ann. Rheum. Dis.* 69, 1367–1369 (2010).
- Liu, R. et al. Bone marrow lesions on magnetic resonance imaging in hand osteoarthritis are associated with pain and interact with synovitis. Osteoarthr. Cartil. 25, 1093–1099 (2017).
- Keen, H. I. et al. The development of a preliminary ultrasonographic scoring system for features of hand osteoarthritis. *Ann. Rheum. Dis.* 67, 651–655 (2008).
- lagnocco, A. et al. The reliability of musculoskeletal ultrasound in the detection of cartilage abnormalities at the metacarpo-phalangeal joints. Osteoarthr. Cartil. 20, 1142–1146 (2012).
- Wittoek, R. et al. Reliability and construct validity of ultrasonography of soft tissue and destructive changes in erosive osteoarthritis of the interphalangeal finger joints: a comparison with MRI. Ann. Rheum. Dis. 70, 278–285 (2011).
- 88. Kortekaas, M. C., Kwok, W. Y., Reijnierse, M., Huizinga, T. W. & Kloppenburg, M. Osteophytes and joint space narrowing are independently associated with pain in finger joints in hand osteoarthritis. *Ann. Rheum. Dis.* 70, 1835–1837 (2011).
- Spolidoro Paschoal, N. O. et al. Interphalangeal joint sonography of symptomatic hand osteoarthritis: clinical and functional correlation. *J. Ultrasound Med.* 36, 311–319 (2017).
- Guermazi, A., Roemer, F. W. & Hayashi, D. Imaging of osteoarthritis: update from a radiological perspective. *Curr. Opin. Rheumatol.* 23, 484–491 (2011).
- Haugen, I. K. et al. Hand osteoarthritis and MRI: development and first validation step of the proposed Oslo hand osteoarthritis MRI score. *Ann. Rheum. Dis.* 70, 1033–1038 (2011).
- Haugen, I. K. et al. Associations between MRI-defined synovitis, bone marrow lesions and structural features and measures of pain and physical function in hand osteoarthritis. Ann. Rheum. Dis. 71, 899–904 (2012)
- osteoarthritis. Ann. Rheum. Dis. 71, 899–904 (2012).

 Sortekaas, M. C. et al. Magnetic resonance imaging in hand osteoarthritis: intraobserver reliability and criterion validity for clinical and structural characteristics. J. Rheumatol. 42, 1224–1230 (2015).
- Ramonda, R. et al. A recently developed MRI scoring system for hand osteoarthritis: its application in a clinical setting. *Clin. Rheumatol.* 35, 2079–2086 (2016).

REVIEWS

- Haugen, I. K. et al. Iterative development and reliability of the OMERACT Hand Osteoarthritis MRI Scoring System. J. Rheumatol. 41, 386–391 (2014).
- Haugen, I. K. et al. The longitudinal reliability and responsiveness of the OMERACT Hand Osteoarthritis Magnetic Resonance Imaging Scoring System (HOAMRIS). J. Rheumatol. 42, 2486–2491 (2015).
- Haugen, I. K. et al. Increasing synovitis and bone marrow lesions are associated with incident joint tenderness in hand osteoarthritis. *Ann. Rheum. Dis.* 75, 702–708 (2016).
- Damman, W. et al. Bone marrow lesions and synovitis on MRI associate with radiographic progression after 2 years in hand osteoarthritis. *Ann. Rheum. Dis.* 76, 214–217 (2017).
- Haugen, I. K. et al. MRI findings predict radiographic progression and development of erosions in hand osteoarthritis. Ann. Rheum. Dis. 75, 117–123 (2016).
- 100. Kortekaas, M. C., Kwok, W. Y., Reijnierse, M. & Kloppenburg, M. Inflammatory ultrasound features show independent associations with progression of structural damage after over 2 years of follow-up in patients with hand osteoarthritis. *Ann. Rheum. Dis.* 74, 1720–1724 (2015).
- 101. Mathiessen, A., Slatkowsky-Christensen, B., Kvien, T. K., Hammer, H. B. & Haugen, I. K. Ultrasound-detected inflammation predicts radiographic progression in hand osteoarthritis after 5 years. *Ann. Rheum. Dis.* 75, 825–830 (2016).
- 102. Keen, H. I., Wakefield, R. J., Hensor, E. M., Emery, P. & Conaghan, P. G. Response of symptoms and synovitis to intra-muscular methylprednisolone in osteoarthritis of the hand: an ultrasonographic study. *Rheumatology (Oxford)*. 49, 1093–1100 (2010).
- 103. Klauser, A. S. et al. Sonographic criteria for therapy follow-up in the course of ultrasound-guided intraarticular injections of hyaluronic acid in hand osteoarthritis. Fur. J. Radiol. 81, 1607–1611 (2012)
- osteoarthritis. Eur. J. Radiol. 81, 1607–1611 (2012). 104. Kortekaas, M. C. et al. Follow-up study of inflammatory ultrasound features in hand osteoarthritis over a period of 3 months: variable as well as constant. Osteoarthr. Cartil. 22, 40–43 (2014).
- 105. Finzel, S. et al. Inflammatory bone spur formation in psoriatic arthritis is different from bone spur formation in hand osteoarthritis. *Arthritis Rheumatol*. 66, 2968–2975 (2014).
- 106. Halilaj, E. et al. The morphology of the thumb carpometacarpal joint does not differ between men and women, but changes with aging and early osteoarthritis. J. Biomech. 47, 2709–2714 (2014).
- Lee, A. T. et al. Trapezium trabecular morphology in carpometacarpal arthritis. *J. Hand. Surg. Am.* 38, 309–315 (2013).
- National Institutes of Health. Optical Imaging. NIH https://report.nih.gov/NIHfactsheets/ViewFactSheet aspx?csid=105 (2013).
- 109. Gompels, L. L., Lim, N. H., Vincent, T. & Paleolog, E. M. In vivo optical imaging in arthritis—an enlightening future? *Rheumatology (Oxford)*. 49, 1436–1446 (2010).
- 110. Haugen, I. K., Slatkowsky-Christensen, B., Bøyesen, P., van der Heijde, D. & Kvien, T. K. Cross-sectional and longitudinal associations between radiographic features and measures of pain and physical function in hand osteoarthritis. Osteoarthr. Cartil. 21, 1191–1198 (2013).
- 111. Barr, A. J. et al. A systematic review of the relationship between subchondral bone features, pain and structural pathology in peripheral joint osteoarthritis. Arthritis Res. Ther. 17, 228 (2015).
- Magnusson, K. et al. Diabetes is associated with increased hand pain in erosive hand osteoarthritis: data from a population-based study. Arthritis Care Res. (Hoboken). 67, 187–195 (2015).
 Lee, H. J., Paik, N. J., Lim, J. Y., Kim, K. W. &
- 113. Lee, H. J., Paik, N. J., Lim, J. Y., Kim, K. W. & Gong, H. S. The impact of digit-related radiographic osteoarthritis of the hand on grip-strength and upper extremity disability. *Clin. Orthop. Relat. Res.* 470, 2202–2208 (2012).
 114. Mancarella, L. et al. Ultrasound detected inflammation
- 114. Mancarella, L. et al. Ultrasound detected inflammation is associated with the development of new bone erosions in hand osteoarthritis: a longitudinal study over 3.9 years. Osteoarthr. Cartil. 23, 1925–1932 (2015).
- Mancarella, L., Addimanda, O., Cavallari, C. & Meliconi, R. Synovial inflammation drives structural damage in hand osteoarthritis: a narrative literature review. Curr. Rheumatol. Rev. 13, 43–50 (2017).
- Damman, W. et al. Do comorbidities play a role in hand osteoarthritis disease burden? Data from hand osteoarthritis secondary care cohort. J. Rheumatol. 44, 1659–1666 (2017).

- 117. Brandt, K. D., Dieppe, P. & Radin, E. L. Commentary: is it useful to subset 'primary' osteoarthritis? A critique based evidence regarding the etiopathogenesis of osteoarthritis. Semin. Arthritis Rheum. 39, 81–95 (2009).
- Droz-Bartholet, F., Verhoeven, F., Prati, C. & Wendling, D. Prevention of hand osteoarthritis by hemiparesis. Arthritis Rheumatol. 68, 647 (2016).
- 119. Tan, A. L. et al. Combined high-resolution magnetic resonance imaging and histological examination to explore the role of ligaments and tendons in the phenotypic expression of early hand osteoarthritis. *Ann. Rheum. Dis.* 65, 1267–1272 (2006).
- Ishimori, M. L. et al. Heritability patterns in hand osteoarthritis: the role of osteophytes. *Arthritis Res. Ther.* 12, R180 (2010).
- 121. Ryder, J. J. et al. Genetic associations in peripheral joint osteoarthritis and spinal degenerative disease: a systematic review. *Ann. Rheum. Dis.* 67, 584–591 (2008).
- 122. Stefánsson, S. E. et al. Genomewide scan for hand osteoarthritis: a novel mutation in matrilin-3.
 Am. J. Hum. Genet. 72, 1448–1459 (2003).
 123. Zhai, G. et al. A genome-wide association study
- 123. Zhai, G. et al. A genome-wide association study suggests that a locus within the ataxin 2 binding protein 1 gene is associated with hand osteoarthritis: the Treat-OA consortium. J. Med. Genet. 46, 614–616 (2009).
 124. Kerkhof, H. J. M. et al. A genome-wide association
- 124. Kerkhof, H. J. M. et al. A genome-wide association study identifies an osteoarthritis susceptibility locus on chromosome 7q22. Arthritis Rheum. 62, 499–510 (2010).
- Hollander, den, W. et al. Genome-wide association and functional studies identify a role for matrix Gla protein in osteoarthritis of the hand. *Ann. Rheum. Dis.* 76, 2046–2053 (2017).
- 126. Styrkarsdottir, U. et al. Severe osteoarthritis of the hand associates with common variants within the ALDH1A2 gene and with rare variants at 1p31. Nat. Cenet. 46, 498–502 (2014).
- 127. Hämäläinen, S. et al. Genetic influences on hand osteoarthritis in Finnish women—a replication study of candidate genes. PLOS ONE 9, e97417 (2014).
- 128. Zhang, R. et al. A comprehensive meta-analysis of association between genetic variants of *GDF5* and osteoarthritis of the knee, hip and hand. *Inflamm. Res.* 64, 405–414 (2015).
- 129. Zhang, F. et al. Association between KLOTHO gene and hand osteoarthritis in a female Caucasian population. YJOCA 15, 624–629 (2007).
- 130. Meulenbelt, I. et al. A genetic association study of the IGF-1 gene and radiological osteoarthritis in a population-based cohort study (the Rotterdam study). Ann. Rheum. Dis. 57, 371–374 (1998).
- Bijsterbosch, J. et al. Association study of candidate genes for the progression of hand osteoarthritis. Osteoarthr. Cartil. 21, 565–569 (2013).
- 132. Taipale, M., Solovieva, S., Leino-Arjas, P. & Männikkö, M. Functional polymorphisms in asporin and CILP together with joint loading predispose to hand osteoarthritis. BMC Genet. 18, 108 (2017).
- 133. Misra, D. et al. Matrix Gla protein polymorphism, but not concentrations, is associated with radiographic hand osteoarthritis. *J. Rheumatol* 38, 1960–1965 (2011).
- 134. Suk, E.-K. et al. Association of ENPP1 gene polymorphisms with hand osteoarthritis in a Chuvasha population. *Arthritis Res. Ther.* 7, R1082–R1090 (2005).
- Kämäräinen, O.-P. et al. Aggrecan core protein of a certain length is protective against hand osteoarthritis YJOCA 14, 1075–1080 (2006).
- 136. Hämäläinen, S., Solovieva, S., Vehmas, T., Leino-Arjas, P. & Hirvonen, A. Variations in the TNFα gene and their interactions with the IL4R and IL10 genes in relation to hand osteoarthritis. BMC Musculoskelet Disord. 15, 311 (2014)
- Vargiolu, M. et al. Interleukin-4/interleukin-4 receptor gene polymorphisms in hand osteoarthritis. *Osteoarthr. Cartil.* 18, 810–816 (2010).
- 138. Blumenfeld, O. et al. Association of interleukin-6 gene polymorphisms with hand osteoarthritis and hand osteoporosis. *Cytokine* 69, 94–101 (2014).
- Näkki, A. et al. Allelic variants of IL1R1 gene associate with severe hand osteoarthritis. BMC Med. Genet. 11, 50 (2010).
- 140. Moxley, G., Han, J., Stern, A. G. & Riley, B. P. Potential influence of IL1B haplotype and IL1A-IL1B-IL1RN extended haplotype on hand osteoarthritis risk. YJOCA 15, 1106–1112 (2007).
- 141. Zhu, L. et al. Polymorphic variants in *ALDH1A2* determine the expression level of ALDH1A2 and

- CYP19A1 in the cartilage of patients undergoing trapeziectomy for severe thumb osteoarthritis. *Osteoarthr. Cartil.* **26**, (Suppl. 1) S157 (2018).
- 142. Ho, L. J. et al. Retinoic acid blocks pro-inflammatory cytokine-induced matrix metalloproteinase production by down-regulating JNK-AP-1 signaling in human chondrocytes. *Biochem. Pharmacol.* 70, 200–208 (2005).
- 143. Stanton, H. et al. Investigating ADAMTS-mediated aggrecanolysis in mouse cartilage. *Nat. Protoc.* 6, 388–404 (2011).
- 144. Watt, F. E. Hand osteoarthritis, menopause and menopausal hormone therapy. *Maturitas* **83**, 13–18 (2016).
- 145. Petrosino, J. M., Disilvestro, D. & Ziouzenkova, O. Aldehyde dehydrogenase 1A1: friend or foe to female metabolism? *Nutrients* 6, 950–973 (2014).
- 146. Hussain, S. et al. Ultrasonography-detected subclinical inflammation in patients with hand osteoarthritis and established rheumatoid arthritis: a comparison between two different pathologies using the same ultrasound examination protocol. *Musculoskeletal Care* 16, 26–31 (2018)
- 147. Kortekaas, M. C., Kwok, W. Y., Reijnierse, M., Stijnen, T. & Kloppenburg, M. Association of inflammation with development of erosions in patients with hand osteoarthritis: a prospective ultrasonography study. Arthritis Rheumatol. 68, 392–397 (2016).
 148. Lennerová, T., Pavelka, K. & Šenolt, L. Biomarkers of
- 148. Lennerová, T., Pavelka, K. & Šenolt, L. Biomarkers of hand osteoarthritis. *Rheumatol. Int.* 38, 725–735 (2018).
- 149. Fioravanti, A. et al. Can adipokines serum levels be used as biomarkers of hand osteoarthritis? *Biomarkers* 23, 265–270 (2018).
- 150. Roux, C. H. et al. MRI and serum biomarkers correlate with radiographic features in painful hand osteoarthritis. Clin. Exp. Rheumatol. 34, 991–998 (2016)
- 151. Spolidoro Paschoal, N. O., Natour, J., Machado, F. S., de Oliveira, H. A. & Furtado, R. N. Effectiveness of triamcinolone hexacetonide intraarticular injection in interphalangeal joints: a 12-week randomized controlled trial in patients with hand osteoarthritis. J. Rheumatol. 42, 1869–1877 (2015).
- 152. Lee, W. et al. Efficacy of hydroxychloroquine in hand osteoarthritis: a randomized, double blind, placebo-controlled trial. Arthritis Care Res. (Hoboken) 70, 1320–1325 (2017).
- 153. Kingsbury, S. R. et al. Hydroxychloroquine effectiveness in reducing symptoms of hand osteoarthritis: a randomized trial. *Ann. Intern. Med.* 168, 385–389 (2018).
- 154. Chevalier, X. et al. Adalimumab in patients with hand osteoarthritis refractory to analgesics and NSAIDs: a randomised, multicentre, double-blind, placebocontrolled trial. Ann. Rheum. Dis. 74, 1697–1705 (2015)
- 155. Aitken, D. et al. A randomised double-blind placebo-controlled crossover trial of HUMira (adalimumab) for erosive hand OsteoaRthritis- the HUMOR trial. Osteoarthr. Cartil. 26, 880–887 (2018)
- 156. Kloppenburg, M. et al. A phase 2a, placebo-controlled, randomized study of ABT-981, an anti-interleukin-1α and -1β dual variable domain immunoglobulin, to treat erosive hand osteoarthritis (EHOA) [abstract OP0168]. Ann. Rheum. Dis. 76, (Suppl. 2) 122 (2017).
- 157. Lue, S., Koppikar, S., Shaikh, K., Mahendira, D. & Towheed, T. E. Systematic review of non-surgical therapies for osteoarthritis of the hand: an update. Osteoarthr. Cartil. 25, 1379–1389 (2017).
- 158. Mahendira, D. & Towheed, T. E. Systematic review of non-surgical therapies for osteoarthritis of the hand: an update. Osteoarthr. Cartil. 17, 1263–1268 (2009).
- 159. Dziedzic, K. S. et al. Implementing core NICE guidelines for osteoarthritis in primary care with a model consultation (MOSAICS): a cluster randomised controlled trial. *Osteoarthr. Cartil.* 26, 43–53 (2018).
 160. Moe, R. H. Effectiveness of an integrated
- 160. Moe, R. H. Effectiveness of an integrated multidisciplinary osteoarthritis outpatient program versus outpatient clinic as usual: a randomized controlled trial. J. Rheumatol. 43, 411–418 (2016).
- Arthritis Research UK. A guidebook for people who have osteoarthritis. Keele University www. arthritisresearchuk.org/arthritis-information/ keele-oa-guide.aspx (2014).
- 162. Jordan, K. P. et al. Effect of a model consultation informed by guidelines on recorded quality of care of osteoarthritis (MOSAICS): a cluster randomised controlled trial in primary care. Osteoarthr. Cartil. 25, 1588–1597 (2017).

- Arthritis Research UK. Osteoarthritis of the hand. Keele University www.keele.ac.uk/media/keeleuniversity ri/primarycare/02%20Hand%20Leaflet%20v.0.10% 2002.02.18%20LC%20(1).pdf (2017).
- 164. Dziedzic, K. et al. Self-management approaches for osteoarthritis in the hand: a 2×2 factorial randomised trial. *Ann. Rheum. Dis.* 74, 108–118 (2015).
 165. Kjeken, I., Grotle, M., Hagen, K. B. & Østerås, N.
- Kjeken, I., Grotle, M., Hagen, K. B. & Østerås, N. Development of an evidence-based exercise programme for people with hand osteoarthritis. Scand. J. Occup. Ther. 22, 103–116 (2015).
 Hennig, T. et al. Effect of home-based hand exercises
- 166. Hennig, T. et al. Effect of home-based hand exercises in women with hand osteoarthritis: a randomised controlled trial. Ann. Rheum. Dis. 74, 1501–1508 (2015).
- 167. Østerås, N. et al. Limited effects of exercises in people with hand osteoarthritis: results from a randomized controlled trial. Osteoarthr. Cartil. 22, 1224–1233 (2014).
- 168. Østerås, N. Exercise for hand osteoarthritis. *Cochrane Database Syst. Rev.* **31**, CD010388 (2017).
- 169. Uthman, O. A. et al. Exercise for lower limb osteoarthritis: systematic review incorporating trial sequential analysis and network meta-analysis. BMJ 347, 15555 (2013).
- 170. Magnusson, K. et al. Body mass index and progressive hand osteoarthritis: data from the Oslo hand osteoarthritis cohort. Scand. J. Rheumatol. 44, 331–336 (2015).
- Jiang, L. Body mass index and hand osteoarthritis susceptibility: an updated meta-analysis. *Int. J. Rheum. Dis.* 19, 1244–1254 (2016).
- 172. Spaans, A. J. Conservative treatment of thumb base osteoarthritis: a systematic review. *J. Hand Surg. Am.* 40, 16–21 (2015).
- Bertozzi, L. İnvestigation of the effect of conservative interventions in thumb carpometacarpal osteoarthritis: systematic review and meta-analysis. *Disabil Rehabil*. 37, 2025–2043 (2015).
- 174. Gooberman-Hill, R. et al. Designing a placebo device: involving service users in clinical trial design. *Health Expect.* 16, 100–110 (2013).
- 175. Arthritis Research UK. Osteoarthritis of the thumb therapy (OTTER) trial. *University of Southampton* https://www.southampton.ac.uk/healthsciences/ research/projects/osteoarthritis_of_the_thumb_ therapy.page (2018).
- National Institute for Health Research. Osteoarthritis thumb therapy trial II. NIHR https://ukctg.nihr.ac. uk/trials/trial-details?trial-details?trialNumber= ISRCTN54744256 (2018).
- 177. Bani, M. A. et al. A custom-made neoprene thumb carpometacarpal orthosis with thermoplastic stabilization: an orthosis that promotes function and improvement in patients with the first carpometacarpal joint osteoarthritis. *Prosthet. Orthot. Int.* 38, 79–82 (2014).
- Hamann, N. et al. Stabilization effectiveness and functionality of different thumb orthoses in female patients with first carpometacarpal joint osteoarthritis. *Clin. Biomech.* 29, 1170–1176 (2014).
- 179. Grenier, M. L., Mendonca, R. & Dalley, P. The effectiveness of orthoses in the conservative management of thumb CMC joint osteoarthritis: an analysis of functional pinch strength. *J. Hand Ther.* 29, 307–313 (2016).
- Valdes, K., Naughton, N. & Algar, L. Linking ICF components to outcome measures for orthotic intervention for CMC OA: a systematic review. *J. Hand Ther.* 29, 396–404 (2016).
- 181. Vegt, A. E. et al. The effect of two different orthoses on pain, hand function, patient satisfaction and preference in patients with thumb carpometacarpal osteoarthritis: a multicentre, crossover, randomised controlled trial. *Bone Joint J.* 99-B, 237–244 (2017)
- 182. Watt, F. E. et al. Night-time immobilization of the distal interphalangeal joint reduces pain and extension deformity in hand osteoarthritis. *Rheumatology* (Oxford). 53, 1142–1149 (2014).
- 183. Hammond, A., Jones, V. & Prior, Y. The effects of compression gloves on hand symptoms and hand function in rheumatoid arthritis and hand osteoarthritis: a systematic review. *Clin. Rehabil.* 30, 213–224 (2016).
- 184. Fortunati, N. A., Fioravanti, A., Seri, G., Cinelli, S. & Tenti, S. May spa therapy be a valid opportunity to treat hand osteoarthritis? A review of clinical trials and mechanisms of action. *Int. J. Biometeorol.* 60, 1–8 (2016).
- 185. Villafañe, J. H. & Herrero, P. Conservative treatment of myofascial trigger points and joint mobilization for

- management in patients with thumb carpometacarpal osteoarthritis. *J. Hand Ther.* **29**, 89–92 (2016).
- 186. Wade, R. G., Paxman, C. B., Tucker, N. C. & Southern, S. Kinesiology taping reduces the pain of finger osteoarthritis: a pilot single-blinded twogroup parallel randomized trial. *J. Pain. Res.* 11, 1281–1288 (2018).
- Paolillo, A. R., Paolillo, F. R., João, J. P., João, H. A. & Bagnato, V. S. Synergic effects of ultrasound and laser on the pain relief in women with hand osteoarthritis. *Lasers Med. Sci.* 30, 279–286 (2015).
 Kloppenburs. M. et al. 2018 update of the EULAR
- 188. Kloppenburg, M. et al. 2018 update of the EULAR recommendations for the management of hand osteoarthritis. Ann. Rheum. Dis. https://doi.org/ 10.1136/annrheumdis-2018-213826 (2018).
- 189. Kroon, F., Kloppenburg, M., Schoones, J. & Carmona, L. Systematic literature review (SLR) for the 2018 update of the EULAR management recommendations for hand osteoarthritis (OA). Ann. Rheum. Dis. 77, 1133 (2018)
- 190. Zou, K. et al. Examination of overall treatment effect and the proportion attributable to contextual effect in osteoarthritis: meta-analysis of randomised controlled trials. Ann. Rheum. Dis. 75, 1964–1970 (2016).
- 191. Zeng, C. et al. Relative efficacy and safety of topical non-steroidal anti-inflammatory drugs for osteoarthritis: a systematic review and network meta-analysis of randomised controlled trials and observational studies. Br. J. Sports. Med. 52, 642–650 (2018).
- 192. Rannou, F., Pelletier, J. P. & Martel-Pelletier, J. Efficacy and safety of topical NSAIDs in the management of osteoarthritis: evidence from real-life setting trials and surveys. Semin. Arthritis Rheum. 45, S18–S21 (2016).
- 193. Laslett, L. L. & Jones, G. Capsaicin for osteoarthritis pain. *Prog. Drug Res.* **68**, 277–291 (2014).
- 194. Monfort, J. et al. Comparative efficacy of intra-articular hyaluronic acid and corticoid injections in osteoarthritis of the first carpometacarpal joint: results of a 6-month single-masked randomized study. *Joint Bone Spine*. 82, 116–121 (2015).
- 195. Jahangiri, A., Moghaddam, F. R. & Najafi, S. Hypertonic dextrose versus corticosteroid local injection for the treatment of osteoarthritis in the first carpometacarpal joint: a double-blind randomized clinical trial. J. Orthop. Sci. 19, 737–743 (2014).
- 196. McCann, P. A., Wakeley, C. J. & Amirfeyz, R. The effect of ultrasound guided steroid injection on progression to surgery in thumb CMC arthritis. *Hand Surg.* 19, 49–52 (2014).
- 197. Trellu, S., Dadoun, S., Berenbaum, F., Fautrel, B. & Gossec, L. Intra-articular injections in thumb osteoarthritis: a systematic review and meta-analysis of randomized controlled trials. *Joint Bone Spine.* 82, 315–319 (2015).
- 198. Kroon, F. P., Rubio, R., Schoones, J. W. & Kloppenburg, M. Intra-articular therapies in the treatment of hand osteoarthritis: a systematic literature review. *Drugs Aging*. 33, 119–133 (2016)
- literature review. *Drugs Aging.* **33**, 119–133 (2016).
 199. National Institute for Health & Care Excellence.
 Non-steroidal anti-inflammatory drugs. *NICE* https://www.nice.org.uk/advice/ktt13/resources/nonsteroidal-antiinflammatory-drugs-58757951055301 (2015).
 200. Sanders, D. et al. Pharmacologic modulation of hand
- 200. Sanders, D. et al. Pharmacologic modulation or nand pain in osteoarthritis: a double-blind placebo-controlled functional magnetic resonance imaging study using naproxen. Arthritis Rheumatol. 67, 741–751 (2015).
- Ma, J., Talukdar, R. & Gainers-Hasugluw, V. Pilot open observations on doxycycline treatment for erosive osteoarthritis of the hand. J. Clin. Rheumatol. 21, 38–39 (2015).
- 202. Park, J. K. et al. Efficacy and tolerability of GCSB-5 for hand osteoarthritis: a randomized, controlled trial. *Clin. Ther.* 38, 1858–1868 (2016).
- 203. Watt, F. E. & Gulati, M. New drug treatments for osteoarthritis: what is on the horizon? *EMJ* 2, 50–58 (2017).
- 204. Grevan, D. E. et al. Preclinical characterisation of the GM-CSF receptor as a therapeutic target in rheumatoid arthritis. Ann. Rheum. Dis. 74, 1924–1930 (2015).
- US National Library of Medicine. ClinicalTrials.gov https://clinicaltrials.gov/ct2/show/NCT02477059 (2018).
- 206. Singh, J. A., Noorbaloochi, S., MacDonald, R. & Maxwell, L. J. Chondroitin for osteoarthritis. *Cochrane Database Syst. Rev.* 28, CD005614 (2015).
- Frouzakis, R., Herren, D. B. & Marks, M. Evaluation of expectations and expectation fulfillment in patients treated for trapeziometacarpal osteoarthritis. *J. Hand Surg. Am.* 40, 483–490 (2015).
- 208. Hochberg, M. C. et al. American College of Rheumatology 2012 recommendations for the use of

- nonpharmacologic and pharmacologic therapies in osteoarthritis of the hand, hip, and knee. *Arthritis Care Res. (Hoboken).* **64**, 465–474 (2012).
- Manara, M. et al. Italian Society for Rheumatology recommendations for the management of hand osteoarthis. *Reumatismo* 65, 167–185 (2013)
- Kloppenburg, M. et al. Report from the OMERACT Hand Osteoarthritis Working Group: set of core domains and preliminary set of instruments for use in clinical trials and observational studies. *J. Rheumatol.* 42, 2190–2197 (2015).
- Riyazi, N. et al. Evidence for familial aggregation of hand, hip, and spine but not knee osteoarthritis in siblings with multiple joint involvement: the GARP study. Ann. Rheum. Dis. 64, 438–443 (2005).
- Andrianakos, A. A. et al. Prevalence of symptomatic knee, hand, and hip osteoarthritis in Greece. The ESORDIG study. J. Rheumatol. 33, 2507–2513 (2006).
- Castell, M. V. et al. Osteoarthritis and frailty in elderly individuals across six European countries: results from the European Project on OSteoArthritis (EPOSA). BMC Musculoskelet. Disord. 15, 359 (2015).
- 214. Kellgren, J. H. & Lawrence, J. S. Radiological assessment of osteo-arthrosis. *Ann. Rheum. Dis.* 16, 494–502 (1957).
- 215. Kellgren, J. H., Jeffrey, M. R. & Ball, J. The Epidemiology of Chronic Rheumatism: Atlas of Standard Radiographs of Arthritis Vol. 2 (Blackwell Scientific Publications, Oxford, UK, 1963).
- Sowers, M. et al. Progression of osteoarthritis of the hand and metacarpal bone loss. A twenty-year followup of incident cases. *Arthritis. Rheum.* 34, 36–42 (1991).
- 217. Hochberg, M. et al. Bone mineral density and osteoarthritis: data from the Baltimore Longitudinal Study of Aging. Osteoarthr. Cartil. 12, 45–48 (2004).
- 218. Wilder, F. V., Barrett, J. P. & Farina, E. J. Joint-specific prevalence of osteoarthritis of the hand. *Osteoarthr. Cartil.* 14, 953–957 (2006).
- 219. Toba, N. et al. Prevalence and involvement patterns of radiographic hand osteoarthritis in Japanese women: the Hizen-Oshima study. J. Bone Miner. Metab. 24, 344–348 (2006).
- 220. Kalichman, L. & Hernández-Molina, G. Hand osteoarthritis: an epidemiological perspective. *Semin. Arthritis. Rheum.* **39**, 465–476 (2010).
- Chaisson, C. E. et al. Radiographic hand osteoarthritis: incidence, patterns, and influence of pre-existing disease in a population based sample. *J. Rheumatol.* 24, 1337–1343 (1997).
- Güler-Yüksel, M. et al. Accelerated metacarpal bone mineral density loss is associated with radiographic progressive hand osteoarthritis. *Ann. Rheum. Dis.* 70, 1625–1630 (2011).
- 223. Hirsch, R. et al. Association of hand and knee osteoarthritis: evidence for a polyarticular disease subset. *Ann. Rheum. Dis.* **55**, 25–29 (1996).
- Dahaghin, S. et al. Prevalence and pattern of radiographic hand osteoarthritis and association with pain and disability (the Rotterdam study). *Ann. Rheum. Dis.* 64, 682–687 (2005).
- 225. Saleh, A. S. et al. Arterial stiffness and hand osteoarthritis: a novel relationship? *Osteoarthr Cartil.* **15**, 357–361 (2009).
- 226. Stankovich, J. et al. Investigation of chromosome 2q in osteoarthritis of the hand: no significant linkage in a Tasmanian population. *Ann. Rheum. Dis.* 61, 1081–1084 (2002).
- Cooley, H. M. et al. The association between hormonal and reproductive factors and hand osteoarthritis. *Maturitas* 45, 257–265 (2003).
- 228. Szoeke, C. E. I. et al. Factors affecting the prevalence of osteoarthritis in healthy middle-aged women: data from the longitudinal Melbourne Women's Midlife Health Project. *Bone* 39, 1149–1155 (2006).
- 229. Zhang, Y. et al. Prevalence of symptomatic hand osteoarthritis and its impact on functional status among the elderly: the Framingham Study. Am. J. Epidemiol. 156, 1021–1027 (2002).
- Hielscher, A. H. et al. Near-infrared diffuse optical tomography. *Dis. Markers.* 18, 313–337 (2002).
- tomography. *Dis. Markers.* **18**, 313–337 (2002).
 231. Yuan, Z., Zhang, Q., Sobel, E. & Jiang, H. Comparison of diffusion approximation and higher order diffusion equations for optical tomography of osteoarthritis. *J. Biomed. Opt.* **14**, 054013 (2009).
- 232. Yuan, Z., Ieong, F. H., Jiang, H. & Sobel, E. S. Osteoarthritis and psoriatic arthritis: findings in three-dimensional biophotonics imaging. *Biomed. Mater. Eng.* 24, 3063–3071 (2014).

REVIEWS

- 233. Xi, L. & Jiang, H. Integrated photoacoustic and diffuse optical tomography system for imaging of human finger joints in vivo. *J. Biophoton.* **9**, 213–217 (2016).
- 234. Etrych, T. et al. Fluorescence optical imaging in anticancer drug delivery. *J. Control. Release.* **226**, 168–181 (2016).
- Werner, S. G. et al. Inflammation assessment in patients with arthritis using a novel in vivo fluorescence optical imaging technology. *Ann. Rheum. Dis.* 71, 504–510 (2012).
- 236. Glimm, A. M., Werner, S. G., Burmester, G. R., Backhaus, M. & Ohrndorf, S. Analysis of distribution and severity of inflammation in patients with osteoarthritis compared to rheumatoid arthritis by ICG-enhanced fluorescence optical imaging and musculoskeletal ultrasound: a pilot study. *Ann. Rheum. Dis.* 75, 566–570 (2016).
- Cernohorsky, P. et al. In-situ imaging of articular cartilage
 of the first carpometacarpal joint using co-registered
 optical coherence tomography and computed
 tomography. J. Biomed. Opt. 17, 060501 (2012).
- Lynch, J. A., Hawkes, D. J. & Buckland-Wright, J. C. Analysis of texture in macroradiographs of osteoarthritic knees using the fractal signature. *Phys. Med. Biol.* 36, 709–722 (1991).
- 239. Wolski, M., Podsiadlo, P., Stachowiak, G. W., Lohmander, L. S. & Englund, M. Differences in trabecular bone texture between knees with and without radiographic osteoarthritis detected by directional fractal signature method. *Osteoarthr. Cartil.* 18, 684–690 (2010).
- 240. Wolski, M., Podsiadlo, P. & Śtachowiak, G. W. Directional fractal signature methods for trabecular bone texture in hand radiographs: data from the Osteoarthritis Initiative. *Med. Phys.* 41, 081914 (2014).
- Mhlanga, J. C., Carrino, J. A., Lodge, M., Wang, H. & Wahl, R. L. 18F-FDG PET of the hands with a dedicated high-resolution PEM system (arthro-PET): correlation with PET/CT, radiography and clinical parameters. *Eur. J. Nucl. Med. Mol. Imag.* 41, 2337–2345 (2014).
- 242. Jonsson, H. et al. The use of digital photographs for the diagnosis of hand osteoarthritis: the AGES-Reykjavik study. BMC Musculoskelet. Disord. 13, 20 (2012).
- 243. Marshall, M. et al. Reliability of assessing hand osteoarthritis on digital photographs and associations

- with radiographic and clinical findings. *Arthritis Care Res. (Hoboken).* **66**, 828–836 (2014).
- 244. Paradowski, P. T., Lohmander, L. S. & Englund, M. Natural history of radiographic features of hand osteoarthritis over 10 years. Osteoarthr. Cartil. 18, 917–922 (2010).
- 245. Bagge, E., Bjelle, A., Valkenburg, H. A. & Svanborg, A. Prevalence of radiographic osteoarthritis in two elderly European populations. *Rheumatol. Int.* 12, 33–38 (1992).
- 246. Plato, C. C. & Norris, A. H. Osteoarthritis of the hand: age-specific joint-digit prevalence rates. *Am. J. Epidemiol.* **109**, 169–180 (1979).
- 247. Yu, D. et al. Annual consultation incidence of osteoarthritis estimated from population-based health care data in England. *Rheumatology (Oxford)* **54**, 2051–2060 (2015).
- 248. Bijsterbosch, J. et al. Clustering of hand osteoarthritis progression and its relationship to progression of osteoarthritis at the knee. *Ann. Rheum. Dis.* 73, 567–572 (2014).
- Bijsterbosch, J. et al. Clinical and radiographic disease course of hand osteoarthritis and determinants of outcome after 6 years. Ann. Rheum. Dis. 70, 68–73 (2011).
- Paradowski, P. T., Lohmander, L. S. & Englund, M.
 The association between metacarpal ratio,
 radiographic hand and knee osteoarthritis and its
 progression after meniscectomy. Osteoarthr. Cartil.
 21, 1053–1057 (2013).
- Yusuf, E. et al. Association between leptin, adiponectin and resistin and long-term progression of hand osteoarthritis. Ann. Rheum. Dis. 70, 1282–1284 (2011).
- 252. Botha-Scheepers, S. et al. Progression of hand osteoarthritis over 2 years: a clinical and radiological follow-up study. Ann. Rheum. Dis. 68, 1260–1264 (2009)
- 253. Čvijetić, S., Kurtagić, N. & Ozegović, D. D. Osteoarthritis of the hands in the rural population: a follow-up study. Eur. J. Epidemiol. 19, 687–691 (2004).
- 254. Hassett, G., Hart, D. J., Doyle, D. V., March, L. & Spector, T. D. The relation between progressive osteoarthritis of the knee and long term progression of osteoarthritis of the hand, hip, and lumbar spine. *Ann. Rheum. Dis.* 65, 623–628 (2006).

Acknowledgements

The work of M.M. and K.D. is supported by the Arthritis Research UK Primary Care Centre (20202), and the work of K.D. is partially funded by a Knowledge Mobilisation Research Fellowship (KMRF-2014-03-002) from the UK National Institute for Health Research (NIHR). The work of T.L.V. and F.E.W. is supported by the Arthritis Research UK Centre for Osteoarthritis Pathogenesis (20205 and 21621) and in part by the NIHR Oxford Biomedical Research Centre (the work of F.E.W.). The views expressed are those of the authors and not necessarily those of the UK National Health Service (NHS), the NIHR or the UK Department of Health.

Author contributions

The authors contributed equally to all aspects of the article.

Competing interests

M.M. declares she has no competing interests. F.E.W. declares that she has received clinical study research funding from Astellas and Pfizer. T.L.V. declares that she was a member of a hand osteoarthritis (OA) advisory board for GlaxoSmithKline in 2017. K.D. declares that she is a member of the 2018 EULAR Guidelines Committee for the management of hand OA.

Publisher's note

Springer Nature remains neutral with regard to jurisdictional claims in published maps and institutional affiliations.

Review criteria

The aim of this Review is to update earlier reviews. published in *Nature Reviews Rheumatology* with evidence from a search over the past 5 years for new original studies, Cochrane reviews and international guidelines. A search for original articles that examined hand osteoarthritis and were published between 1 January 2012 and 10 October 2017 was performed in MEDLINE. The title and abstracts were searched using the following terms: "osteoarthritis" or "OA" and "hand", "finger", "thumb", "interphalangeal", "inter phalangeal", "MCP", "carpometacarpolalnageal", "carpo metacarpolalnageal", "trapezioscaphoid", "trapezio scaphoid", "TS", "erosive", "nodal" or "node". All full-text papers and articles in the English language were reviewed. The authors also searched the reference lists of identified articles for further relevant papers.